

## Clinicopathologic characteristics of HER2-positive pure mucinous carcinoma of the breast

Yunjeong Jang<sup>1</sup>, Hera Jung<sup>1</sup>, Han-Na Kim<sup>1</sup>, Youjeong Seo<sup>1</sup>, Emad Alsharif<sup>2</sup>, Seok Jin Nam<sup>3</sup>, Seok Won Kim<sup>3</sup>, Jeong Eon Lee<sup>3</sup>, Yeon Hee Park<sup>4</sup>, Eun Yoon Cho<sup>1</sup>, Soo Youn Cho<sup>1</sup>

 <sup>1</sup>Department of Pathology and Translational Genomics, Samsung Medical Center, Sungkyunkwan University College of Medicine, Seoul, Korea;
 <sup>2</sup>Division of Breast and Endocrine Surgery, Specialized Surgical Unit, King Abdullah Medical City, Makkah, Saudi Arabia;
 <sup>3</sup>Division of Breast Surgery, Department of Surgery, <sup>4</sup>Division of Hematology-Oncology, Department of Medicine, Samsung Medical Center, Sungkyunkwan University School of Medicine, Seoul, Korea

**Background:** Pure mucinous carcinoma (PMC) is a rare type of breast cancer, estimated to represent 2% of invasive breast cancer. PMC is typically positive for estrogen receptors (ER) and progesterone receptors (PR) and negative for human epidermal growth factor receptor 2 (HER2). The clinicopathologic characteristics of HER2-positive PMC have not been investigated. **Methods:** Pathology archives were searched for PMC diagnosed from January 1999 to April 2018. Clinicopathologic data and microscopic findings were reviewed and compared between HER2-positive PMC and HER2-negative PMC. We also analyzed the differences in disease-free survival (DFS) and overall survival according to clinicopathologic parameters including HER2 status in overall PMC cases. **Results:** There were 21 HER2-positive cases (4.8%) in 438 PMCs. The average tumor size of HER2-positive PMC was 32.21 mm ( $\pm$ 26.55). Lymph node metastasis was present in seven cases. Compared to HER2-negative PMC, HER2-positive PMC presented with a more advanced T category (p<.001), more frequent lymph node metastasis (p=.009), and a higher nuclear and histologic grade (p<.001). Microscopically, signet ring cells were frequently observed in HER2-positive PMC (p<.001), whereas a micropapillary pattern was more frequent in HER2-negative PMC (p=.012). HER2-positive PMC was more frequently negative for ER (33.3% vs. 1.2%) and PR (28.6% vs. 7.2%) than HER2-negative PMC and showed a high Ki-67 labeling index. During follow-up, distant metastasis and recurrence developed in three HER2-positive PMC patients. Multivariate analysis revealed that only HER2-positivity and lymph node status were significantly associated with DFS. **Conclusions:** Our results suggest that HER2-positive PMC is a more aggressive subgroup of PMC. HER2 positivity should be considered for adequate management of PMC.

Key Words: Breast neoplasms; Receptor, ErbB-2; Pure mucinous adenocarcinoma

Received: September 10, 2019 Revised: October 23, 2019 Accepted: October 24, 2019

Corresponding Author: Soo Youn Cho, MD, PhD, Department of Pathology and Translational Genomics, Samsung Medical Center, Sungkyunkwan University School of Medicine, 81 Irwon-ro, Gangnam-gu, Seoul 06351, Korea

Tel: +82-2-3410-2817, Fax: +82-2-3410-0025, E-mail: sooyoun.cho@samsung.com

Corresponding Author: Eun Yoon Cho, MD, PhD, Department of Pathology and Translational Genomics, Samsung Medical Center, Sungkyunkwan University School of Medicine, 81 Irwon-ro, Gangnam-gu, Seoul 06351, Korea

Tel: +82-2-3410-2796, Fax: +82-2-3410-0025, E-mail: eunyoon.cho@samsung.com

Breast mucinous carcinoma (MC) is defined as floating tumor clusters within extracellular mucin pools [1]. MC is divided into two subtypes, pure and mixed, according to the proportion of mucinous component in the tumor [1]. Pure MC (PMC) is composed of more than 90% mucinous component, is a rare type of breast cancer accounting for approximately 2% of invasive cancers, and usually occurs in elderly patients (> 55 years) [1,2]. PMC generally has a low nuclear grade and good prognosis [1,3].

Typical PMC is positive for estrogen receptor (ER) and progesterone receptor (PR), whereas it is negative for human epidermal growth factor receptor 2 (HER2) [1,3,4]. While HER2 overexpression occurs in 15%–20% of invasive breast cancers [5], it has been reported in only 2.6–9.0% of PMC [4,6-8]. Clinicopathologic characteristics of HER2-positive PMC have not been studied well because of the rarity of this entity. Herein, we investigate the clinicopathologic characteristics of HER2positive PMC.

## MATERIALS AND METHODS

### Patients and data

The pathology archives of Samsung Medical Center were searched, and 637 PMC cases were diagnosed from January 1999 to April 2018, which accounted for 2.9% of 22,318 invasive breast cancer cases. Clinicopathologic data were archived from electronic medical records and pathology reports and comprised of sex, age, type of procedure, tumor size, nuclear grade, histologic grade, lymph node status, presence of lymphovascular invasion (LVI), extensive intraductal component (EIC), chemotherapy, hormonal therapy, radiotherapy, recurrence status, distant metastasis, and death. TNM classification was designated according to the 8th edition of the American Joint Committee on Cancer. Cases were excluded if (1) the tumor were composed of less than 90% MC (i.e., mixed MC), (2) multiple synchronous carcinomas occurred with one or more tumors of non-mucinous histology that were of comparable size or larger than the PMC, (3) tumor size was less than 0.1 cm (microinvasive carcinoma), (4) surgery was not performed, or (5) tumor slides were not available for review. Ultimately, 438 PMC cases were included.

### Histologic review

Tumor slides were re-evaluated by two pathologists (Y.J. Jang and S.Y. Cho). Nuclear grade and histologic grade were classified on the basis of the Bloom-Richardson grading system [1]. EIC was defined as more than 25% ductal carcinoma in situ area within the invasive carcinoma [1]. Cases were subdivided into type A or type B depending on the cellularity of tumor cells,

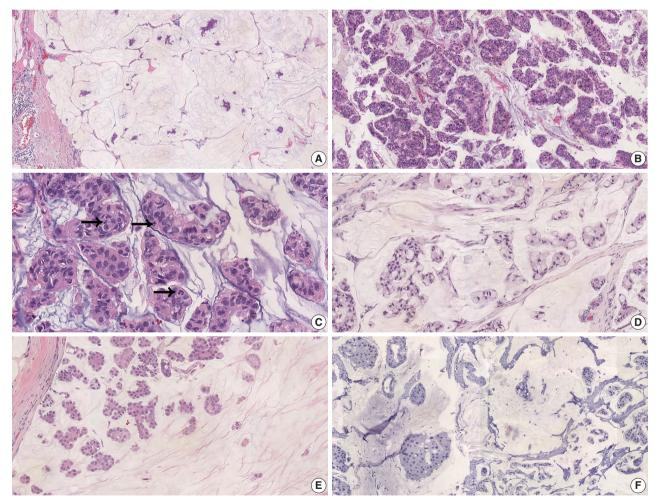

Fig. 1. Pure mucinous carcinoma (PMC). (A) Hypocellular type A PMC with abundant extracellular mucin pool. (B) Hypercellular type B pattern. (C) Human epidermal growth factor receptor 2 (HER2)–positive PMC shows high nuclear and histologic grade. There are frequent mitoses (arrows). (D) Some HER2-positive PMC shows extensive signet ring cell differentiation. (E) Some PMC presents a micropapillary pattern. (F) HER2-positive PMC is frequently negative for estrogen receptor.

i.e., classic, hypocellular tumors with more extracellular mucin were classified as type A (Fig. 1A), and hypercellular PMC with large cell clusters were classified as type B (Fig. 1B) [1]. The presence of a micropapillary component or signet ring cells was also evaluated.

### Immunohistochemistry and silver in situ hybridization

Immunohistochemistry (IHC) for ER (1:200, clone 6F11, Bond-Max System, Novocastra, Newcastle upon Tyne, UK), PR (1:800, clone 16, Bond-Max System, Novocastra), HER2 (4B5, BenchMark XT, Ventana, Tucson, AZ, USA), and Ki-67 (1:200, clone MIB-1, Bond-III, Dako, Glostrup, Denmark) was performed on formalin-fixed paraffin-embedded (FFPE) tissue. Silver in situ hybridization (SISH) analysis was performed using INFORM DDISH HER-2 SISH probe kits (BenchMark XT, Ventana) on FFPE tissue. ER and PR were considered positive when at least 1% of tumor cells showed nuclear staining according to the American Society of Clinical Oncology/College of American Pathologists guidelines [9]. HER2 was considered positive if  $\geq 10\%$  of tumor cells showed 3+ staining by IHC or 2+ staining by IHC with amplification using SISH [10]. The Ki-67 labeling index was determined via automated image analysis. After the Ki-67–stained slide was scanned under  $\times 20$  magnification (Ventana iScan), the percentage of positively stained cells was calculated using image analysis software (Ventana Virtuoso, ver. 5.6).

### Statistical analysis

Categorical variables were analyzed using t tests and chi-square tests. Disease-free survival (DFS) and overall survival (OS) were defined as the duration from pathologic diagnosis to recurrence/ progression and death, respectively. DFS and OS were plotted using the Kaplan-Meier method. A log-rank test was used to evaluate differences in survival. Multivariate analyses were performed to assess the prognostic factors for survival using a Cox proportional

Table 1. Clinicopathologic features of HER2-positive pure mucinous carcinoma

Case	Age (yr)	Sex	Procedu	ure	Mass size (mm)	T category	No. of positive LNs	N category	Nuclear grade	Histologic grade	ER	PR	Type A/B	Structure	Recurrence	Follow- up	Trastuzumab
1	60	F	Т	А	30.0	2	0	0	3		-	-	В	SRC		NED	ND
2	41	F	В	S	15.0	1	0	0	3		+	+	В	None		NED	ND
3	43	F	Т	S	3.0	1	0	0	2	II	+	+	А	None		NED	ND
4	28	F	В	S	15.0	1	0	0	3		+	+	В	SRC		NED	ND
5	60	F	Т	А	70.0	3	1	1	3		-	-	А	MP/SRC		NED	ND
6	43	F	В	S	4.0	1	0	0	2	II	-	+	А	None		NED	ND
7	53	F	Т	S	4.5	1	0	0	2	II	+	-	В	SRC		NED	ND
8	46	F	Т	А	65/60ª	3	5	2	2	ll	-	-	А	MP/SRC		DOD	ND
9	39	F	Т	A	38.0	2	0	0	2	ll	+	+	NA	None	recurrence Metastasis to lung and brain	DOC	ND
10	55	F	В	S	15.0	1	0	0	3	111	+	+	А	MP		NED	NA
11	37	F	В	S	55/0ª	3	NAb	NA <sup>b</sup>	2	II	-	+	В	SRC		NED	Done <sup>c</sup>
12	46	F	Т	А	85/70ª	3	7	2	3		+	+	А	None		NED	Done <sup>c</sup>
13	48	F	В	А	90/80ª	3	1	1	2	II	+	+	А	SRC		NED	Donec
14	63	F	В	S	16.0	1	0	0	3		+	+	А	SRC		NED	Done
15	40	F	В	А	30/10ª	2	2	1	NA	NA	+	+	NA	NA		NED	Done
16	38	F	В	S	12.0	1	0	0	2	II	-	-	А	MP		NED	Done
17	32	F	Т	А	16.0	1	0	0	3		+	+	А	SRC		NED	Done
18	34	F	В	S	40.0	2	0	0	2	II	-	-	А	SRC		NED	Done
19	41	F	Т	А	41.0	2	2	1	3		+	+	В	SRC		NED	Done
20	50	F	В	S	16.0	1	0	0	2	II	+	+	А	SRC		NED	Done
21	54	F	Т	A	16/19ª	1	22	3	3	III	+	+	A	MP	Metastasis to skin and lung	DOC	Done

HER2, human epidermal growth factor receptor 2; ER, estrogen receptor; PR, progesterone receptor; F, female; T, total mastectomy; A, axillary lymph node dissection; SRC, signet ring cells; NED, no evidence of disease; ND, not done; B, breast conserving surgery; S, sentinel lymph node biopsy; MP, micropapillary; DOD, died of disease; NA, not applicable; DOC, died of other cause.

<sup>a</sup>For cases with neoadjuvant chemotherapy, tumor size before/after treatment were recorded; <sup>b</sup>In this patient, lymph node metastasis was suspected in radiologic images, but pathologic confirmation was not performed due to pathologic complete response; <sup>c</sup>Used trastuzumab for neoadjuvant chemotherapy. hazards model. A p-value less than .05 was considered statistically significant. All statistical analyses were performed using SPSS software ver. 25.0 (IBM Corp., Armonk, NY, USA).

### Ethics statement

This study was approved by the Institutional Review Board of Samsung Medical Center, and the need for informed consent was waived (IRB No. 2019-08-051).

### RESULTS

# Basic characteristics of HER2-positive pure mucinous carcinoma

Basic clinicopathologic characteristics are summarized in Table 1. Twenty-one HER2-positive cases were included, accounting for 4.8% of 438 PMC. Seventeen cases were HER2 IHC 3+, and the remaining four cases showed equivocal (2+) staining, of which HER2 amplification were confirmed using SISH. All 21 patients were female, and their mean age was 45 years. Ten patients underwent total mastectomy, and 11 patients underwent conserving surgery. Axillary lymph node dissection was performed in 10 cases, and sentinel node biopsy alone was performed in the remaining 11 cases. Six patients received neoadjuvant chemotherapy, and their T category before treatment was cT1 in one case, cT2 in one case, and cT3 in four cases. Among them, three patients (cases Nos. 11, 12, and 13) received neoadjuvant chemotherapy including trastuzumab. One patient showed pathologic complete response (case No. 11). The T category of the remaining 15 patients was pT1 in 10 cases, pT2 in four cases, and pT3 in one case. Nodal metastasis was present in seven cases (35.0%). Eleven patients received trastuzumab treatment after surgery. Distant metastasis occurred in two patients (9.5%) (lung and brain, one; skin and lung, one each), and local recurrence occurred in one patient (4.8%). Distant metastasis and local recurrence occurred in two of nine patients without trastuzumab treatment (22.2%) and one of 11 patients with trastuzumab treatment (9.1%) (p = .421).

## Microscopic findings of HER2-positive pure mucinous carcinoma

Nuclear grade was two in 10 cases (50.0%) and three in 10 cases (50.0%). Histologic grade was II in 10 cases (50.0%) and III in 10 cases (50.0%) (Fig. 1C). EIC was present in 10 cases (50.0%). LVI was present in five cases (25%). Thirteen cases (68.4%) were classified as type A, and six cases (31.6%) were classified as type B. Signet ring cells were present in 12 cases (60.0%) (Fig.

1D). In two cases, the tumor was comprised of >90% of signet ring cells. The micropapillary component was present in five cases (25.0%) (Fig. 1E). ER was positive in 14 cases (66.7%) and negative in seven cases (33.3%) (Fig. 1F). PR was positive in 15 cases (71.4%) and negative in six cases (28.6%).

## Comparison of clinicopathologic characteristics between HER2-positive and HER2-negative pure mucinous carcinoma

Clinicopathologic characteristics of HER2-positive and HER2negative PMC are summarized in Table 2. Average follow-up duration was 69 months (range, 1 to 227 months). Mean age was younger in the HER2-positive group without statistical significance (p = .073). Tumor size was larger (p < .001) and axillary lymph node metastasis was more common in the HER2-positive group (p = .009). Nuclear and histologic grades were higher in the HER2-positive group than in the HER2-negative group (p < .001 and p < .001). Distribution of tumor type (mucinous type A or B) was similar in the two groups (p = .940). The micropapillary pattern was more frequent in HER2-negative PMC (p = .012), whereas signet ring cells were frequently observed in the HER2-positive PMC (p < .001). In HER2-positive PMC, EIC was more common (50.0% vs. 21.9%, p = .011), and LVI tended to occur more frequently without statistical significance (25.0% vs. 12.2, p = .158). ER was negative in seven HER2positive PMC (33.3%), while there were only five HER2-negative PMC (1.2%) (p < .001). PR was negative in six cases of HER2positive PMC (28.6%); in contrast, PR was negative in 30 cases of HER2-negative PMC (7.2%) (p = .005). HER2-positive PMC cases showed a more frequent high Ki-67 labeling index (≥20%) (p = .006).

### Prognosis of pure mucinous carcinoma

Recurrence or distant metastasis occurred in 16 cases (3.7%), and 17 deaths were observed. In three cases, the cause of death was breast cancer (HER2-negative PMC, two cases; HER2-positive PMC, one case). Nuclear and histologic grades, T category, lymph node status, IVI, and HER2 status were significantly associated with DFS in univariate analysis using a log-rank test (Table 3). The 10-year DFS was significantly lower in HER2-positive PMC (DFS, 78.1% vs 93.9%, p = .001) (Fig. 2). In multivariate analysis, only lymph node status and HER2 positivity were significantly associated with DFS (relative risk [RR], 4.818; p = .005 and RR, 7.822; p = .002) (Table 4). In univariate analysis of OS, lymph node status and HER2 positivity had significance. In multivariate analysis, only lymph node status retained significance (RR, 11.72; p = .045) (Table 4).

HER2-positive	pure	mucinous	carcinoma	٠	99
---------------	------	----------	-----------	---	----

	Total	HER2-	HER2-	p-
Variable	(n = 438)	negative PMC (n=417)	positive PMC (n=21)	value
Age (yr)	49.92	50.15	45.29	.073
Sex				
Female	431	410	21	
Male	7	7	0	
Tumor size (mm)	$21.3 \pm 14.41$	$20.73 \pm 13.34$	32.21 ± 26.55	<.001
T category				<.001
T1	242	231 (55.5)	11 (52.4)	
T2	174	169 (40.6)	5 (23.8)	
Т3	21	16 (3.8)	5 (23.8)	
Lymph node statusª			. ,	.009
Negative	378	365 (88.0)	13 (65.0)	
Positive	57	50 (12.0)	7 (35.0)	
Nuclear grade <sup>a</sup>		(	(20.0)	<.001
1	200	200 (48.0)	0	
2	217	207 (49.6)	10 (50.0)	
3	20	10 (2.4)	10 (50.0)	
Histologic grade <sup>a</sup>	20	10 (2.1)	10 (00.0)	<.001
	248	248 (59.5)	0	<.001
1	166	156 (37.4)	10 (50.0)	
	23	13 (3.1)	10 (50.0)	
ER	20	10 (0.1)	10 (00.0)	<.001
Negative	12	5 (1.2)	7 (33.3)	<.001
Positive	424	410 (98.8)	14 (66.7)	
PR	424	410 (90.0)	14 (00.7)	005
	00	00 (7 0)		.005
Negative	36	30 (7.2)	6 (28.6)	
Positive	400	385 (92.8)	15 (71.4)	000
KI-67ª	0.4.4		0 (50.0)	.006
<20%	244	236 (84.6)	8 (53.3)	
≥20%	50	43 (15.4)	7 (46.7)	
Type A/B <sup>a</sup>			10 (00 1)	.940
A	301	288 (69.2)	13 (68.4)	
В	134	128 (30.8)	6 (31.6)	
EICa		a		.011
Negative	328	318 (78.1)	10 (50.0)	
Positive	99	89 (21.9)	10 (50.0)	
LVI <sup>a</sup>				.158
Absent	346	331 (87.8)	15 (75.0)	
Present	51	46 (12.2)	5 (25.0)	
MPa				.012
Absent	207	192 (46.2)	15 (75.0)	
Present	229	224 (53.8)	5 (25.0)	
SRCª				<.001
Absent	376	368 (88.5)	8 (40.0)	
Present	60	48 (11.5)	12 (60.0)	
Operation				.182
Excision	7	7 (1.7)	0	
Conserving surgery	299	288 (69.1)	11 (52.4)	
Total mastectomy	132	122 (29.3)	10 (47.6)	
Lymph node dissection		. ,	. ,	.011
Sentinel biopsy	329	318 (76.8)	11 (52.4)	

Table 2. Clinicopathologic characteristics of patients with HER2-

(Continued)

Variable	Total (n = 438)	HER2- negative PMC (n=417)	HER2- positive PMC (n=21)	p- value
Axillary dissection	106	96 (23.2)	10 (47.6)	
Chemotherapy <sup>a</sup>				<.001
No	320	315 (76.1)	5 (25.0)	
Yes	114	99 (23.9)	15 (75.0)	
Trastuzumab treatment <sup>a</sup>				
No			9 (45.0)	
Yes			11 (55.0)	
Radiotherapy <sup>a</sup>				.199
No	119	111 (26.9)	8 (40.0)	
Yes	314	302 (73.1)	12 (60.0)	
Hormone therapy <sup>a</sup>				.001
No	11	7 (1.7)	4 (20.0)	
Yes	420	404 (98.3)	16 (80.0)	

Values are presented as number (%) or mean±standard deviation. HER2, human epidermal growth factor receptor 2; PMC, pure mucinous carcinoma; ER, estrogen receptor; PR, progesterone receptor; EIC, extensive intraductal component; LVI, lymphovascular invasion; MP, micropapillary pattern; SRC, signet ring cell pattern. <sup>a</sup>There are some missing data.

 Table 3. Univariate analysis of DFS and OS using Kaplan-Meier

 plot and log-rank test in pure mucinous carcinoma

	p-va	alue
	DFS	OS
T category	.003	.072
Node metastasis	<.001	.011
Nuclear grade	.003	.548
Histologic grade	.021	.494
ER	.588	.103
PR	.296	.755
HER2	.001	.026
Ki-67 (≥20%)	.395	-
Type A/B	.127	.877
Structure (MP)	.761	.085
Structure (SRC)	.788	.515
EIC	.772	.914
LVI	<.001	.127

DFS, disease-free survival; OS, overall survival; ER, estrogen receptor; PR, progesterone receptor; MP, micropapillary pattern; SRC, signet ring cell pattern; EIC, extensive intraductal component; LVI, lymphovascular invasion.

## DISCUSSION

PMC is a rare subtype of breast cancer characterized by extracellular mucin pools with floating tumor cells [1]. Typical PMC belongs to the luminal A molecular subtype; most PMC is low grade, positive for ER and/or PR, and negative for HER2 [1-4]. PMC generally shows favorable prognosis. However, some studies reported that ER/PR negativity and high grade are associated with a poor prognosis in PMC [11,12].

While HER2 amplification occurs in 15%-20% of invasive

breast cancer [5], it is very rare in PMC and is reported to occur in 2.6%–9% of cases [4,6-8]. In our cohort, 4.8% of PMC showed HER2 positivity, consistent with previous studies. HER2-positive breast cancer is typically poorly differentiated and high grade, has high rates of cell proliferation and lymph node involvement, and is relatively resistant to certain types of chemotherapy [13]. Clinicopathologic characteristics of HER2-positive PMC have not been well investigated because of its very low incidence. This study was the first to describe clinicopathologic features of HER2-positive PMC in a large series. HER2-positive PMC showed higher nuclear and histologic grades, more frequent

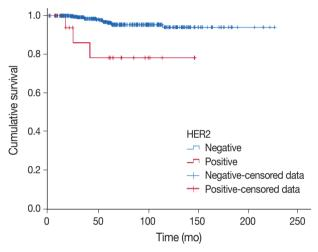

Fig. 2. Kaplan-Meier plots for disease-free survival of pure mucinous carcinoma according to human epidermal growth factor receptor 2 (HER2) status.

axillary lymph node metastasis, and a more advanced stage at the time of diagnosis than HER2-negative PMC. HER2 status was significantly associated with DFS in multivariate and univariate analyses. However, this would have to be further validated because of the few events in our series. Recently, Gwark et al. [14] also reported worse prognosis of HER2-positive PMC among PMC cases that were hormone receptor positive and node negative with a tumor size  $\geq$  3 cm.

Clinically, HER2-positive PMC has important implications for patient management. Although there was no difference in recurrence or survival according to trastuzumab treatment in this study, the effects of anti-HER2 agents including trastuzumab on survival of HER2-positive breast cancers are well known [5]. Our result might be due to the limited number of cases. Besides, we experienced a case of HER2-positive PMC with pathologic complete response after neoadjuvant chemotherapy with trastuzumab and pertuzumab (case No. 11) [15]. Gwark et al. [14] also reported better prognosis of patients treated with trastuzumab than without trastuzumab among HER2-positive hormone receptor-positive PMC. In our study population, only 11 patients received trastuzumab as either neoadjuvant or adjuvant treatment. None of the patients who were initially diagnosed before 2009 received trastuzumab, whereas all but three patients who were diagnosed after 2009 received trastuzumab treatment. Tumors of two patients were too small (0.4 cm and 0.45 cm), and in one patient, trastuzumab use was uncheckable because of her referral to an outside hospital. Clinicians should be aware of HER2positive PMC and manage according to immunophenotype of

Table 4. Multivariate analysis of DFS and OS using the Cox proportion hazard model in pure mucinous carcinoma

	DFS		OS	
	Multivariate RR (95% CI)	p-value	Multivariate RR (96% CI)	p-value
T category				
1	1	.535	-	
2	1.069 (0.275-4.156)	.924		
3	2.892 (0.411-20.324)	.286		
Node metastasis	4.818 (1.609-14.424)	.005	11.724 (1.059–129.775)	.045
Nuclear grade				
1	1	.629	-	
2	2.532 (0.345-18.608)	.361		
3	5.113 (0.046–565.687)	.497		
Histologic grade				
	1	.977	-	
II	1.091 (0.207-5.742)	.918		
	0.731 (0.008–66.579)	.892		
HER2	7.822 (2.130–28.722)	.002	2.738 (0.189-39.568)	.460
LVI	2.355 (0.559–9.928)	.243	-	

DFS, disease-free survival; OS, overall survival; RR, relative risk; Cl, confidence interval; HER2, human epidermal growth factor receptor 2; LVI, lymphovascular invasion.

Previous case reports of our group and others reported signet ring cell components in HER2-positive PMC [15-17]. Micropapillary features have been suggested to have an association with HER2 positivity [18]. Thus, we evaluated micropapilla and signet ring cells in PMC. Interestingly, the presence of signet ring cells was significantly associated with HER2 positivity in PMC, with 12/20 cases showing signet ring cells (60.0%). In contrast, 48 HER2-negative PMC patients (11.5%) showed signet ring cell differentiation. Extracellular mucin pools are a characteristic feature of PMC, and intracellular accumulation of mucin is a feature of signet ring cells. Coexistence of extracellular and intracellular mucin with HER2 positivity remains unexplained. Although carcinomas with signet ring cell differentiation are not a distinct disease entity in the World Health Organization classification [1], our result suggests signet ring cell differentiation may represent a specific histologic feature associated with HER2 positivity in PMC [15-17]. Micropapillary features were quite common in overall PMC (53.8%) and were more frequently observed in HER2-negative PMCs than in HER2-positive PMCs. The prognostic significance of micropapillary features in PMC remains controversial. Some studies suggested more aggressive behavior of PMC with micropapillary features [19], whereas others showed no association [20]. Recently, Xu et al. [21] reported that micropapillary features are common in PMC (80%), and micropapillary features with low nuclear grade are associated with indolent biologic behavior. This might explain the discordant results of previous studies and frequent presence of micropapillary features in HER2-negative PMC in our study.

Typical PMC is a luminal A type breast cancer with low nuclear grade, high ER expression, and HER2 negativity. However, as shown in this study, there is a minor proportion of HER2-positive PMCs, which showed aggressive histologic and clinical features, including high nuclear grade, high histologic grade, large tumor size, a frequent extensive intraductal component, and lymph node metastasis. Signet ring cells were also significantly associated with HER2-positive PMC. Finally, HER2 positivity in PMC was significantly associated with poor DFS in univariate and multivariate analyses. Consideration of HER2 positivity in PMC is important for treatment decisions regarding the use of HER2 target therapy.

## ORCID

Yunjeong Jang: https://orcid.org/0000-0002-8997-9686 Hera Jung: https://orcid.org/0000-0002-4269-1546 Han-Na Kim: https://orcid.org/0000-0001-5171-3658 Youjeong Seo: https://orcid.org/0000-0003-4595-3836 Emad Alsharif: https://orcid.org/0000-0002-6433-4697 Seok Jin Nam: https://orcid.org/0000-0003-1072-8954 Seok Won Kim: https://orcid.org/0000-0003-1072-8954 Jeong Eon Lee: https://orcid.org/0000-0003-0037-2456 Yeon Hee Park: https://orcid.org/0000-0003-4156-9212 Eun Yoon Cho: https://orcid.org/0000-0001-5849-3600 Soo Youn Cho: https://orcid.org/0000-0001-9714-7575

### **Author Contributions**

Conceptualization: SYC, EYC, JEL.

Data Curation: YJ. Formal analysis: YJ, SYC. Investigation: YJ, HJ, HNK, YS, EA, SJN, SWK, JEL, YHP. Project administration: YJ, YS. Supervision: SYC, EYC. Writing—original draft: YJ, SYC. Writing—review & editing: YJ, SYC, EYC.

### **Conflicts of Interest**

The authors declare that they have no potential conflicts of interest.

## Funding

No funding to declare.

## REFERENCES

- Lakhani SR, Ellis IO, Schnitt SJ, Tan PH, van de Vijver MJ. WHO classification of tumours of the breast. 4th ed. Lyon: IARC Press, 2012.
- Di Saverio S, Gutierrez J, Avisar E. A retrospective review with long term follow up of 11,400 cases of pure mucinous breast carcinoma. Breast Cancer Res Treat 2008; 111: 541-7.
- Barkley CR, Ligibel JA, Wong JS, Lipsitz S, Smith BL, Golshan M. Mucinous breast carcinoma: a large contemporary series. Am J Surg 2008; 196: 549-51.
- Lacroix-Triki M, Suarez PH, MacKay A, et al. Mucinous carcinoma of the breast is genomically distinct from invasive ductal carcinomas of no special type. J Pathol 2010; 222: 282-98.
- Loibl S, Gianni L. HER2-positive breast cancer. Lancet 2017; 389: 2415-29.
- Bae SY, Choi MY, Cho DH, Lee JE, Nam SJ, Yang JH. Mucinous carcinoma of the breast in comparison with invasive ductal carcinoma: clinicopathologic characteristics and prognosis. J Breast Cancer

2011; 14: 308-13.

- Pan B, Yao R, Shi J, et al. Prognosis of subtypes of the mucinous breast carcinoma in Chinese women: a population-based study of 32-year experience (1983-2014). Oncotarget 2016; 7: 38864-75.
- Ranade A, Batra R, Sandhu G, Chitale RA, Balderacchi J. Clinicopathological evaluation of 100 cases of mucinous carcinoma of breast with emphasis on axillary staging and special reference to a micropapillary pattern. J Clin Pathol 2010; 63: 1043-7.
- Hammond ME, Hayes DF, Dowsett M, et al. American Society of Clinical Oncology/College Of American Pathologists guideline recommendations for immunohistochemical testing of estrogen and progesterone receptors in breast cancer. J Clin Oncol 2010; 28: 2784-95.
- Wolff AC, Hammond ME, Hicks DG, et al. Recommendations for human epidermal growth factor receptor 2 testing in breast cancer: American Society of Clinical Oncology/College of American Pathologists clinical practice guideline update. J Clin Oncol 2013; 31: 3997-4013.
- Fu J, Wu L, Jiang M, et al. Clinical nomogram for predicting survival outcomes in early mucinous breast cancer. PLoS One 2016; 11: e0164921.
- Avisar E, Khan MA, Axelrod D, Oza K. Pure mucinous carcinoma of the breast: a clinicopathologic correlation study. Ann Surg Oncol 1998; 5: 447-51.
- Burstein HJ. The distinctive nature of HER2-positive breast cancers. N Engl J Med 2005; 353: 1652-4.
- 14. Gwark SC, Lee HS, Lee Y, et al. Clinical implication of HER2 status

in hormone receptor-positive mucinous breast cancer. Ann Surg Oncol 2019; 26: 2166-74.

- Jang Y, Cho EY, Cho SY. Human epidermal growth factor receptor 2-positive mucinous carcinoma with signet ring cell differentiation, which showed complete response after neoadjuvant chemotherapy. J Breast Cancer 2019; 22: 336-40.
- Kim HM, Kim EK, Koo JS. Mucinous carcinoma with extensive signet ring cell differentiation: a case report. J Pathol Transl Med 2017; 51: 176-9.
- Leung KM, Yeoh GP, Chan JK, Cheung PS, Chan KW. Ductal type signet ring cell carcinoma of breast with growth pattern of pure mucinous carcinoma. Pathology 2011; 43: 282-4.
- Varga Z, Zhao J, Ohlschlegel C, Odermatt B, Heitz PU. Preferential HER-2/neu overexpression and/or amplification in aggressive histological subtypes of invasive breast cancer. Histopathology 2004; 44: 332-8.
- Barbashina V, Corben AD, Akram M, Vallejo C, Tan LK. Mucinous micropapillary carcinoma of the breast: an aggressive counterpart to conventional pure mucinous tumors. Hum Pathol 2013; 44: 1577-85.
- 20. Kim HJ, Park K, Kim JY, Kang G, Gwak G, Park I. Prognostic significance of a micropapillary pattern in pure mucinous carcinoma of the breast: comparative analysis with micropapillary carcinoma. J Pathol Transl Med 2017; 51: 403-9.
- Xu X, Bi R, Shui R, et al. Micropapillary pattern in pure mucinous carcinoma of the breast: does it matter or not? Histopathology 2019; 74: 248-55.