A case of concomitant *EGFR/ALK* alteration against a mutated *EGFR* background in early-stage lung adenocarcinoma

Ki-Chang Lee¹, Jiwon Koh², Doo Hyun Chung², Yoon Kyung Jeon^{2,3}

¹Seoul National University College of Medicine, Seoul; ²Department of Pathology, Seoul National University Hospital, Seoul National University College of Medicine, Seoul; ³Cancer Research Institute, Seoul National University, Seoul, Korea

Rare cases of lung adenocarcinoma (LUAD) with concomitant epidermal growth factor receptor (*EGFR*) mutation and anaplastic lymphoma kinase (*ALK*) translocation have been reported. However, their clonal and evolutional relationship remains unclear. We report a case of early-stage *EGFR*-mutated LUAD with a focal concomitant *EGFR/ALK* alteration. A 63-year-old male underwent lobectomy to remove a 1.9-cm-sized lung nodule, which was diagnosed with *EGFR*-mutated LUAD. ALK immunohistochemistry (IHC) showed focal positivity within the part of the tumor characterized by lepidic pattern, also confirmed by fluorescence in-situ hybridization (FISH). Targeted next-generation sequencing was performed separately on the ALK IHC/FISH-positive and -negative areas. *EGFR* L833V/L858R mutations were detected in both areas, whereas *EML4* (echinoderm microtubule-associated protein-like 4)-*ALK* translocations was confirmed only in the ALK IHC/FISH-positive area, suggesting the divergence of an *EGFR/ALK* co-altered subclone from the original *EGFR*-mutant clone. Our study suggests that concurrent alterations of *EGFR* and *ALK* can arise via divergent tumor evolution, even in the relatively early phases of tumorigenesis.

Key Words: Lung adenocarcinoma; Epidermal growth factor receptor; Anaplastic lymphoma kinase; Concomitant alteration; Targeted gene sequencing

Received: November 11, 2020 Accepted: December 16, 2020

Corresponding Author: Yoon Kyung Jeon, MD, PhD, Department of Pathology, Seoul National University Hospital, Seoul National University College of Medicine, 103 Daehak-ro, Jongno-gu, Seoul 03080, Korea

Tel: +82-2-740-8323, Fax: +82-2-743-5530, E-mail: ykjeon@snu.ac.kr

Lung adenocarcinoma (LUAD) accounts for > 40% of lung cancers. It consists of several heterogeneous molecular subtypes defined by their oncogenic driver mutations [1,2]. Correctly classifying the molecular subtypes of LUAD is important in clinical practice because the presence of a certain driver mutation opens up therapeutic options that can improve the survival of patients with LUAD [1,2]. Epidermal growth factor receptor (EGFR) mutations and anaplastic lymphoma kinase (ALK) translocations are two of the most important oncogenic drivers in LUAD [2]. Although they are considered to be mutually exclusive [3], recent studies have shown that in some cases, albeit rarely, both EGFR mutation and ALK translocation are present in LUAD [4-9]. Most of those cases share several clinicopathological characteristics, including their advanced stage (III or IV) and a tumor morphology characteristic of LUAD due to translocated ALK [7]. In addition, in two cases, the immunohistochemistry (IHC) results suggested that the mutant-EGFR protein was expressed in the same tumor population as the ALK fusion protein [5,8]. However, here we report a case of early-stage LUAD with a concomitant *EGFR/ALK* alteration in which the *ALK* translocation was spatially segregated in a focal tumor area with a lepidic morphology.

CASE REPORT

A 63-year-old male patient who was a never-smoker presented with an incidentally found solitary pulmonary nodule. A pure ground-glass nodule (GGN) at the right lower lobe (RLL) had been detected 3 years previously, and a recent follow-up chest computed tomography (CT) exam had shown a GGN ~1.7 cm in diameter with a 0.5-cm solid portion (Fig. 1A, B). A positron emission tomography–CT fusion scan showed mild uptake by the GGN but no other hypermetabolic lesion (Fig. 1C). A lobectomy of the RLL was performed, and pathologic evaluation

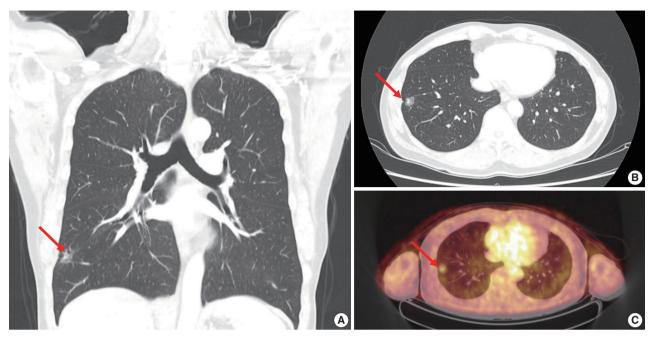

Fig. 1. Radiologic findings of the ground-glass nodule (GGN). (A, B) Coronal and axial computed tomography scan reveals a 1.7-cm GGN (arrows) with an inner solid portion measuring 0.5 cm in the right lower lobe of the lung. (C) The GGN (arrow) shows mild uptake on the positron emission tomography–computed tomography fusion scan, and no other hypermetabolic lesions are found.

of the lesion confirmed a primary LUAD, $1.9 \times 1.4 \times 1.3$ cm in size, with a predominantly acinar pattern but also associated lepidic and papillary patterns. There was no evidence of pleural invasion or nodal metastasis (pT1bN0, IA) (Fig. 2).

Tests for *EGFR* mutation and *ALK* translocation were carried out as part of the routine molecular work-ups for non–small cell lung cancer (NSCLC). A missense mutation in *EGFR* exon 21 (L858R) was found by *EGFR* PANAMutyper (PANAGENE, Daejeon, Korea). ALK IHC (clone D5F3, Cell Signaling Technology, Danvers, MA, USA) showed focal positivity within the part of the tumor characterized by lepidic pattern (Fig. 2). Fluorescence in-situ hybridization (FISH) using a break-apart probe (Abbott Molecular Inc., Des Plaines, IL, USA) confirmed an *ALK* translocation in the ALK-positive area and its absence in the ALK-negative area of the tumor.

Targeted next-generation sequencing (NGS) using Axen Cancer Panel 1 (Macrogen Inc., Seoul, Korea), comprising 88 cancerrelated genes, was performed separately on the ALK IHC/FISHpositive and ALK IHC/FISH-negative tumor tissue. ALK IHC/ FISH-positive area was carefully microdissected from formalinfixed, paraffin-embedded (FFPE) slide as shown in Fig 2, and ALK IHC/FISH-negative tumor tissue was obtained from a separate FFPE block with no ALK IHC-positive portions. The tissue from ALK IHC/FISH-negative area harbored *EGFR* L858R (variant allele frequency [VAF], 20.0%) and EGFR L833V (VAF,

https://jpatholtm.org/

19.5%) mutations (Fig. 3A). The two *EGFR* mutations were found in the same read, suggesting their presence in the same allele. Targeted sequencing of the ALK IHC/FISH-positive area revealed an *EML4* (echinoderm microtubule-associated protein-like 4)-*ALK* fusion with breakpoints occurring at intron 18 of *EML4* and intron 19 of *ALK* (Fig. 3B), as well as the same *EGFR* L858R and L833V mutations found in the ALK IHC/FISH-negative area, albeit at lower VAFs (5.9% and 3.4%, respectively) (Fig. 3A).

DISCUSSION

Here we report a case of early-stage LUAD with concomitant *EGFR* and *ALK* alterations. In the mutated *EGFR* background of the tumor, a focal area with an additional *ALK* translocation was identified by IHC and FISH. NGS confirmed that the ALK-positive lesion harbored dual *EGFR* and *ALK* alterations and that identical *EGFR* mutations were shared by both ALK-positive and -negative portions of the tumor, suggesting the divergence of an *EGFR/ALK* co-altered subclone from the original *EGFR*-mutant clone.

Both *EGFR* and *ALK* alterations are major driver mutations in LUAD, and was considered to be mutually exclusive [3]. However, rare cases with concomitant *EGFR* and *ALK* alterations have been reported [4-9]. The prevalence of concomitant *EGFR*

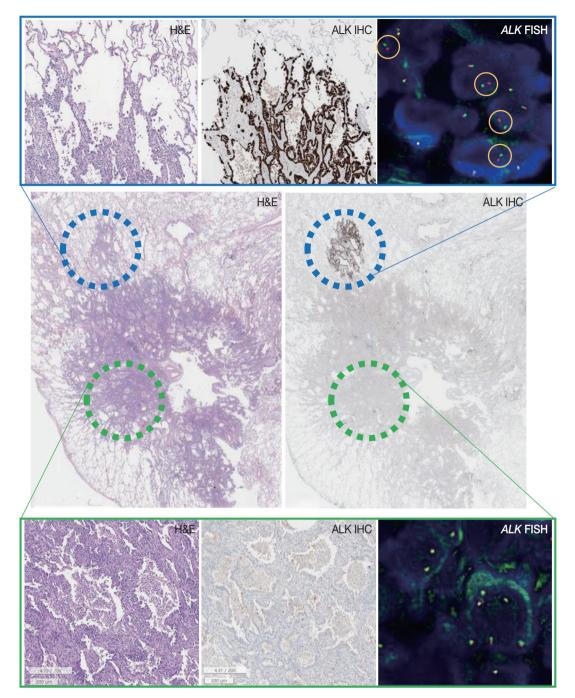

Fig. 2. Pathologic features of the tumor. Microscopic evaluation of the tumor section shows lung adenocarcinoma with a predominantly acinar pattern (green circle) but also a lepidic portion (blue circle). Anaplastic lymphoma kinase (ALK) immunohistochemistry (IHC) reveals the focal expression of ALK within the part of the tumor showing lepidic growth. On *ALK* fluorescence in-situ hybridization (FISH), split signals (yellow circles) are seen within the ALK IHC-positive area whereas the ALK IHC-negative area is conformed as negative. H&E, hematoxylin and eosin.

mutation and ALK translocation among NSCLC patients was estimated to be 0.9% [6]. Although our case is not the first report of a LUAD carrying both *EGFR* and *ALK* alterations, its clinicopathological features were unique.

In previous reports of LUAD with concomitant EGFR/ALK

alterations, the tumors were often clinically advanced [4,5,7-10], whereas in our patient the tumor was stage IA LUAD. These findings suggest that co-alterations of EGFR and ALK can occur in the very early phase of tumorigenesis. Pathologic evaluation of the tumor revealed the lepidic growth pattern of the ALK-pos-

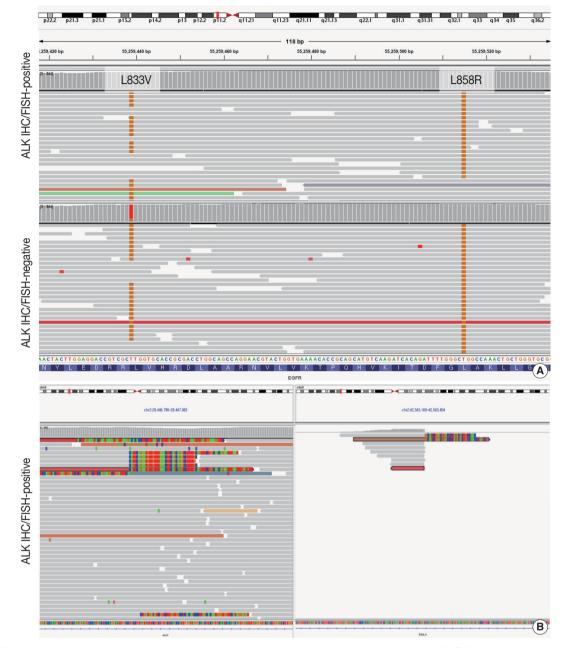

Fig. 3. Results of targeted sequencing of the anaplastic lymphoma kinase (ALK) immunohistochemistry (IHC)/fluorescence in-situ hybridization (FISH)–positive and -negative portions of the tumor. (A) Next-generation sequencing identified epidermal growth factor receptor (*EGFR*) L858R and L833V point mutations in both the *ALK* IHC/FISH-positive and -negative portions of the tumor, albeit with different variant allele frequencies. Tissues for targeted sequencing were obtained from separate slides to avoid potential contamination. Since both *EGFR* mutations were found in the same read, it is likely that they occurred in the same allele. (B) Soft clipped reads of *ALK* (left) and *EML4* (echinoderm microtubule-associated protein-like 4) (right) with breakpoints at intron 18 of *EML4* and intron 19 of *ALK* were found in the *ALK* IHC/FISH-positive portion of the tumor and suggested the fusion of the two genes.

itive portion whereas the pattern in the ALK-negative portion was predominantly acinar. LUADs with concomitant *EGFR/ALK* alterations frequently exhibited a solid, cribriform, or micropapillary patterns [7], while our case suggests that LUAD with co-altered *EGFR/ALK* can also include low-grade histologic

patterns. These findings demonstrate that LUAD with concomitant *EGFR/ALK* alterations is not limited to a single morphology but may, instead, be characterized by a wide histologic spectrum.

Despite previous reports of concomitant *EGFR/ALK* co-altered LUADs, the spatial and sequential contexts of the two altera-

tions are poorly understood. Yang et al. [5] identified seven cases of LUAD with co-localized expression of mutant EGFR and ALK, determined in serial sections of the FFPE tumor samples. Their observations evidenced the intra-tumor and potential intracellular coexistence of EGFR and ALK alterations in certain LUADs. Our case also shows that EGFR and ALK can be co-altered in LUAD within the same tumor population, as verified by targeted sequencing. Moreover, the sequencing results provided additional insights, by revealing combined L858R and L833V mutations in the EGFR gene. This is an extremely rare finding, with only a single case identified among 783 NSCLCs analyzed [11]. Thus, it is highly unlikely that the EGFR L858R and L833V mutations in the ALK-positive and ALK-negative areas occurred independently, de novo; rather, a more plausible scenario is that the two-point mutations arose as a single first hit, followed by ALK translocation in a subclone stemming from the main tumor that subsequently followed a divergent evolution.

The spatial distribution of the mutant *EGFR* and *ALK* fusion proteins in two advanced LUAD cases was previously analyzed using IHC, and the homogeneous co-localization of the *EGFR/ALK* alterations was determined in both [8]. This finding contrasts with the present case, in which the *ALK* translocation was likely to have been a sub-clonal event that gives rise to LUAD with co-altered *EGFR/ALK*. Further studies are needed to verify that, in tumorigenesis of LUAD with concomitant *EGFR/ALK* alterations, the two events were indeed consecutive.

Nevertheless, the possibility of collision tumor cannot be completely ruled out; current extraction-based, bulk sequencing cannot verify that two *EGFR* mutations and *ALK* translocation exist in the very same tumor cell. However, we performed NGS after careful microdissection of the tumor area showing lepidic pattern, where virtually every tumor cells stained positive for ALK protein. This implies that the likelihood of the presence of *EGFR*-only-mutated tumor cell population within the microdissected area would be extremely low. Recent advances in single-cell sequencing technology would help deciphering the clonal events in single-cell resolution.

There is currently no consensus regarding the treatment of LUAD with concomitant *EGFR/ALK* alterations, and conflicting results on the efficacy of EGFR tyrosine kinase inhibitors (TKI) versus ALK inhibitors as first-line treatment have been reported [4-9]. Won et al. [4] found that the clinical outcome of patients treated with ALK inhibitors was substantially better than that of patients treated with EGFR TKIs. However, based on their own multi-center retrospective analysis and review of published data, Schmid et al. [9] concluded that *EGFR/ALK* co-altered

LUADs were more likely to be resistant to ALK inhibitors than to EGFR TKIs. Yang et al. [5] attempted to explain these conflicting results by considering the phosphorylation status of EGFR and ALK as potential predictive biomarkers of treatment response, but the number of patients analyzed was too small to draw definitive conclusions.

In our patient, although kinase inhibitor treatment was not needed, as the tumor was small enough to be locally excised, it is reasonable to assume that the treatment response would have been better with an EGFR TKI than with an ALK inhibitor, because the *ALK* translocation was present only in a subclone of the tumor. Identification of the initial genetic alteration may therefore aid in determining the primary driver mutation in *EGFR/ALK* co-altered LUAD, even in advance-stage tumors, as it may, in turn, lead to optimal treatment selection.

In summary, we report a case of early-stage, *EGFR*-mutated LUAD with a focal *EGFR/ALK* co-alteration. Our study suggests that concurrent mutations of *EGFR* and *ALK* can arise via divergent tumor evolution, even in the relatively early phases of tumorigenesis.

Ethics Statement

This study was approved by the Institutional Review Board (IRB) of Seoul National University Hospital (No. H-1911-035-1077) and written informed consent from the patient was waived by IRB decision.

ORCID

Ki-Chang Lee Jiwon Koh Doo Hyun Chung Yoon Kyung Jeon https://orcid.org/0000-0003-2358-8698 https://orcid.org/0000-0002-7687-6477 https://orcid.org/0000-0002-9948-8485 https://orcid.org/0000-0001-8466-9681

Author Contributions

Conceptualization: YKJ, DHC. Data curation: KCL, JK. Formal analysis: KCL, JK, YKJ. Investigation: KCL, JK. Visualization: KCL, JK. Writing original draft: KCL, JK, YKJ. Writing—review & editing: YKJ, DHC. Approval of final manuscript: all authors.

Conflicts of Interest

The authors declare that they have no potential conflicts of interest.

Funding Statement

This study was funded by Basic Science Research Program (grant No.: NRF-2016R1D1A1B01015964) through the National Research Foundation (NRF) funded by the Ministry of Education, Science and Technology (MEST).

References

- 1. Zheng M. Classification and pathology of lung cancer. Surg Oncol Clin N Am 2016; 25: 447-68.
- 2. Lindeman NI, Cagle PT, Aisner DL, et al. Updated molecular testing guideline for the selection of lung cancer patients for treatment with targeted tyrosine kinase inhibitors: guideline from the College

of American Pathologists, the International Association for the Study of Lung Cancer, and the Association for Molecular Pathology. Arch Pathol Lab Med 2018; 142: 321-46.

- Gainor JF, Varghese AM, Ou SH, et al. *ALK* rearrangements are mutually exclusive with mutations in *EGFR* or *KRAS*: an analysis of 1,683 patients with non-small cell lung cancer. Clin Cancer Res 2013; 19: 4273-81.
- 4. Won JK, Keam B, Koh J, et al. Concomitant *ALK* translocation and *EGFR* mutation in lung cancer: a comparison of direct sequencing and sensitive assays and the impact on responsiveness to tyrosine kinase inhibitor. Ann Oncol 2015; 26: 348-54.
- Yang JJ, Zhang XC, Su J, et al. Lung cancers with concomitant EGFR mutations and ALK rearrangements: diverse responses to EGFR-TKI and crizotinib in relation to diverse receptors phosphorylation. Clin Cancer Res 2014; 20: 1383-92.
- Lee JK, Kim TM, Koh Y, et al. Differential sensitivities to tyrosine kinase inhibitors in NSCLC harboring *EGFR* mutation and *ALK* translocation. Lung Cancer 2012; 77: 460-3.
- 7. Lee T, Lee B, Choi YL, Han J, Ahn MJ, Um SW. Non-small cell lung

cancer with concomitant *EGFR*, *KRAS*, and *ALK* mutation: clinicopathologic features of 12 cases. J Pathol Transl Med 2016; 50: 197-203.

- Baldi L, Mengoli MC, Bisagni A, Banzi MC, Boni C, Rossi G. Concomitant *EGFR* mutation and *ALK* rearrangement in lung adenocarcinoma is more frequent than expected: report of a case and review of the literature with demonstration of genes alteration into the same tumor cells. Lung Cancer 2014; 86: 291-5.
- Schmid S, Gautschi O, Rothschild S, et al. Clinical outcome of ALK-positive non-small cell lung cancer (NSCLC) patients with de novo *EGFR* or *KRAS* co-mutations receiving tyrosine kinase inhibitors (TKIs). J Thorac Oncol 2017; 12: 681-8.
- Fan J, Dai X, Wang Z, et al. Concomitant *EGFR* mutation and *EML4-ALK* rearrangement in lung adenocarcinoma is more frequent in multifocal lesions. Clin Lung Cancer 2019; 20: e517-30.
- Hata A, Yoshioka H, Fujita S, et al. Complex mutations in the epidermal growth factor receptor gene in non-small cell lung cancer. J Thorac Oncol 2010; 5: 1524-8.