



Gastric crystal-storing histiocytosis with concomitant mucosa-associated lymphoid tissue lymphoma

Mee Joo¹, Nam-Hoon Kim²

¹Department of Pathology, Ilsan Paik Hospital, Inje University College of Medicine, Goyang; ²Division of Gastroenterology and Hepatology, Department of Internal Medicine, Ilsan Paik Hospital, Inje University College of Medicine, Goyang, Korea

Crystal-storing histiocytosis (CSH) is a rare entity that is characterized by intrahistiocytic accumulation of crystallized immunoglobulins. CSH is not a malignant process per se, but the majority of CSH cases are associated with underlying lymphoproliferative disorder. Although CSH can occur in a variety of organs, gastric CSH is very rare. We present a localized gastric CSH with concomitant mucosa-associated lymphoid tissue (MALT) lymphoma, manifesting as an ulcer bleeding in a 56-year-old man. Histologically, the biopsied gastric mucosa demonstrated expansion of the lamina propria by prominent collections of large eosinophilic mononuclear cells containing fibrillary crystalloid inclusions. Immunohistochemical studies revealed that the crystal-storing cells were histiocytes harboring kappa light chain-restricted immunoglobulin crystals. Within the lesion, atypical centrocyte-like cells forming lymphoepithelial lesions were seen, consistent with MALT lymphoma. Since this entity is rare and unfamiliar, difficulties in diagnosis may arise. Particularly, in this case, the lymphomatous area was obscured by florid CSH, making the diagnosis more challenging.

Key Words: Crystal-storing histiocytosis; Mucosa-associated lymphoid tissue lymphoma; Stomach

Received: March 10, 2020 Revised: April 8, 2020 Accepted: April 20, 2020 Corresponding Author: Mee Joo, MD, PhD, Department of Pathology, Inje University Ilsan Paik Hospital, 170 Juhwa-ro, Ilsanseo-gu, Goyang 10380, Korea Tel: +82-31-910-7141, Fax: +82-31-910-7139, E-mail: mjoo@paik.ac.kr

Crystal-storing histiocytosis (CSH) is a rare entity that is characterized by prominent collections of histiocytes with a distinctive intracytoplasmic accumulation of immunoglobulin crystals [1-4]. The name CSH is descriptive and sounds harmless, but up to 90% of cases are associated with an underlying lymphoproliferative or plasma cell disorder, such as multiple myeloma, lymphoplasmacytic lymphoma, or monoclonal gammopathy of undetermined significance [2-4]. That is, CSH is an under-recognized paraneoplastic phenomenon, and the awareness of CSH may help to detect a hidden malignancy. CSH can be overlooked if so subtle, while extensive CSH can obscure a concomitant lymphoma. We herein describe the histologic findings of CSH associated with mucosa-associated lymphoid tissue (MALT) lymphoma in detail, to be aware of this rare entity and facilitate a proper diagnosis.

CASE REPORT

A 79-year-old man was admitted to our hospital with melena

and hematemesis lasting for 5 hours. He denied any previous history of gastrointestinal bleeding. His medical history included lacunar infarct, hypertension, and dementia. He was taking Aspirin Protect (100 mg/day). Laboratory test demonstrated anemia (hemoglobin, 9 g/dL; hematocrit, 26.7%), but otherwise normal complete blood counts. Emergency endoscopy and colonoscopy were performed. Colonoscopy showed no bleeding focus. Esophagogastroduodenoscopy revealed a 1 cm-sized active ulcer with an eroded vessel in the high body (Fig. 1A), which was treated with epinephrine injection and argon plasma coagulation. The surrounding mucosa was hyperemic and friable. A flat nodular lesion with irregular margin and discoloration was also seen in the low body (Fig. 1B). Multiple biopsy specimens were obtained from the margin, the surrounding area of the ulcer, and the flat nodular lesion. Microscopically, all biopsy specimens showed marked expansion of the lamina propria by sheets of large mononuclear cells with brightly eosinophilic cytoplasm and eccentric small bland nuclei (Fig. 1C, D). At higher magnification, abundant eosinophilic cytoplasm contained fibrillary,

332

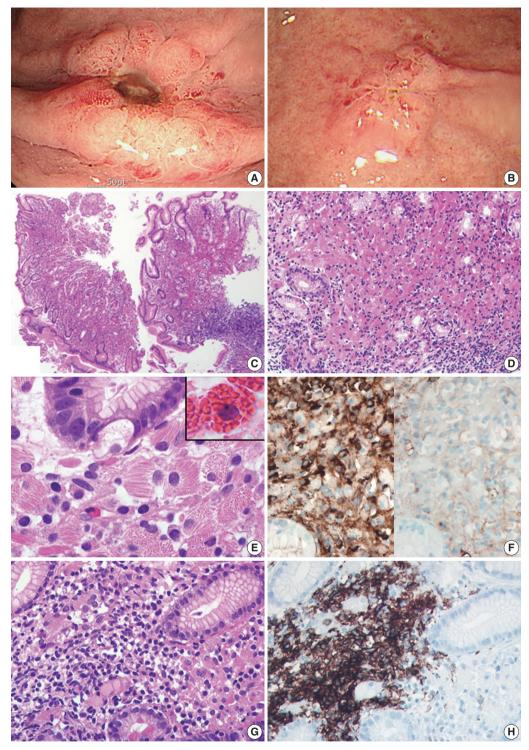

Fig. 1. Esophagogastroduodenoscopy reveals an active ulcer surrounded by elevated hyperemic mucosa in the high body (A) and another flat erosive lesion showing hypertrophic folds and nodularity in the low body (B). (C, D) Microscopically, all the biopsy specimen demonstrates dense infiltration of large eosinophilic mononuclear cells and lymphocytes, along with remarkable decreases in gastric glands. (E) At higher magnification, infiltrating mononuclear cells are packed with eosinophilic, fibrillary, needle-like crystalloid inclusions displacing nuclei, which are different from Mott cells that have grape-like intracytoplasmic spherical inclusions (inset). (F) Immunohistochemically, both crystalstoring cells and lymphoplasma cells show kappa light chain restriction: they are positive for kappa (left) and negative for lambda (right) immunostains. (G) Atypical small- to intermediate-sized lymphoid cells infiltrate adjacent gastric glands to form a lymphoepithelial lesion, which are CD20-positive centrocyte-like cells (H).

Table 1. Clinical and pathological findings of previously published cases of gastric crystal-storing histiocytosis in the English literature

Year	Study	Sex/Age (yr)	Endoscopic finding	Helicobacter pylori infection	Associated neoplasm	lg light chai	n Follow-up data
1999	Jones et al. [1]	F/35	NS	NS	Thymic lymphoma	Polyclonal	Persist
2006	Stewart and Spagnolo [7]	M/82	Gastritis	Yes	No	Lambda	Died of unrelated cause
2006	Stewart and Spagnolo [7]	M/81	Gastritis	Yes	No	Insufficient	No symptoms or lesion
2006	Stewart and Spagnolo [7]	F/52	Erosion	Yes	No	Lambda	No symptoms or lesion
2007	Joo et al. [8]	F/56	Polyps	Yes	No	Polyclonal	No residual lesion
2013	Yano et al. [9]	F/55	Discoloration with granularity	Yes	No	Polyclonal	Alive without disease
2014	Vaid et al. [10]	M/NS	Discolored patch	NS	No	Kappa	No
2016	Kanagal-Shamanna et al. [4]	M/43	Nodule	NS	MALT lymphoma	Kappa	Alive without disease
2016	Kanagal-Shamanna et al. [4]	M/51	NS	NS	Multiple myeloma	Lambda	No
2018	Arnold et al. [6]	а	Discoloration with granularity	Yes	MALT lymphoma	Kappa	Persist
2018	Arnold et al. [6]	а	Discoloration with granularity	Yes	MALT lymphoma	Kappa	Persist
2018	Arnold et al. [6]	а	Malignant-appearing mass	No	Mantle cell lymphoma	Lambda	Died of lymphoma
2018	Arnold et al. [6]	а	Malignant-appearing mass	No	DLBCL	Kappa	Died of lymphoma
2020	Present case	M/79	Ulcer, flat nodularity	No	MALT lymphoma	Kappa	No

F, female; NS, not stated; M, male; MALT, mucosa-associated lymphoid tissue; DLBCL, diffuse large B cell lymphoma.

alnoluding 2 females and 2 males with age range from 56 to 82.

needle-like, non-refractile crystalloid inclusions (Fig. 1E). Immunohistochemical studies revealed that these crystal-storing cells were histiocytes harboring kappa light chain-restricted immunoglobulin crystals; they were diffusely positive for CD68 and kappa light chain (Fig. 1F, left), but negative for lambda light chain (Fig. 1F, right), desmin, smooth muscle actin, \$100 protein, CD117, CD1a, and cytokeratin. Also, there were multifocal aggregates of atypical lymphocytes and plasma cells, which also showed kappa light chain restriction. Atypical lymphocytes forming lymphoepithelial lesions were CD20-positive B cells (Fig. 1G, H), and the diagnosis of CSH associated with MALT lymphoma was rendered accordingly. It was not easy to identify the lymphoepithelial lesions due to overwhelming accumulation of crystal-storing histiocytes. Helicobacter pylori-like organisms were not observed histologically, and the result of Campylobacter-like organism test was also negative. The patient refused to undergo bone marrow biopsy. Abdominal and pelvic computed tomography revealed no lymph node enlargement or organomegaly.

DISCUSSION

To date, about 130 cases of CSH have been reported in a wide variety of organs, including bone marrow, lymph nodes, liver, spleen, lungs, gastrointestinal tract, kidney, central nervous system, and skin [1-5]. It may present as either localized (a single deposit involving only one organ or site) or generalized (multiple deposits involving more than one organ or site) forms [2]. Localized CSH is more frequent than generalized CSH (about

70% versus 30%) [2-3,5]. The vast majority of the reported CSH cases had underlying lymphoproliferative or plasma cell disorder with monotypic kappa light chain [2-4]. CSH is extremely rare in the stomach, and until now, 14 cases of gastric CSH (including the present one) have been described in the English literature [1,4,6-10]. The detailed clinical and pathological findings of these patients are summarized in Table 1. The 14 patients reported included 8 men and 6 women with a mean age at diagnosis of 61 years (range, 35 to 82 years). There were one generalized (7.1%) and 13 localized (92.9%) forms. Among them, eight patients (57%) had a concomitant or subsequent lymphoplasmacytic malignancy: four MALT lymphomas with kappa-restriction, one mantle cell lymphoma with lambda-restriction, one diffuse large B cell lymphoma with kappa-restriction, one multiple myeloma with lambda-restriction, and one metachronous thymic lymphoma. Five patients (35.7%) had no associated disease except H. pylori infection, and the remaining one patient showed no etiologic condition. Four of the patients who had *H. pylori* infection alone did not develop other gastric lesion or symptoms during the follow up period [7-9]. Compared to other organs, gastric CSH predominantly manifested as a localized form, and about half of the cases were not related to clonal lymphoproliferative disorders: instead, they were frequently associated with H. pylori-associated gastri-

The differential diagnosis of CSH may include a variety of conditions characterized by collections of large eosinophilic tumor cells (adult rhabdomyoma, granular cell tumor, and oncocytic neoplasms) or histiocytic aggregation (Langerhans cell

histiocytosis, fibrous histiocytoma, xanthogranuloma, Gaucher's disease, malakoplakia, and mycobacterial or fungal infection) [2-4,6]. However, considering the distinctive intracytoplasmic immunoglobulin crystal and gastric location, Russell body gastritis (RBG) may be the most difficult differential diagnosis. RBG is another rare entity characterized by aberrant immunoglobulin deposits in the stomach [11]. Unlike CSH consisting of predominantly histiocytes with crystallized immunoglobulin in the lysosome, RBG is composed of plasma cells with small condensed spherical immunoglobulin surrounded by endoplasmic reticulum membrane (called Mott cells) [12]. Besides histological picture displaying diffuse proliferation of large eosinophilic mononuclear cells in the lamina propria, RBG cases also share similar features, such as frequent kappa light chain restriction of accumulated immunoglobulin (43%) and strong association with H. pylori infection (67%) [11]. There were two cases of RBG related to lymphoplasmacytic neoplasm: one with concomitant MALT lymphoma and another with metachronous multiple myeloma three years after RBG diagnosis [13,14]. However, so far, RBG has been considered a unique inflammatory reaction rather than a paraneoplastic phenomenon. Thus, gastric CSH seems to be more significant than RBG in the aspect of association with lymphoproliferative disorder.

In conclusion, although CSH rarely manifests in the stomach, the recognition of CSH is important to initiate a clinical work-up searching for the underlying neoplasm or associated cause. Therefore, once the diagnosis of CSH is rendered, pathologists have to provide prompt notification to the clinician. Sometimes, CSH can be so extensive as to obscure the concomitant neoplasm. Thus, pathologists should be aware of the detailed histological features of CSH to avoid misdiagnosis and also should have a high level of suspicion for the presence of accompanying lymphoproliferative disorder.

Ethics Statement

This study was approved by the Institutional Review Board of Inje University Ilsan Paik Hospital with a waiver of informed consent (IRB No. ISPAIK 2020-02-004) and performed in accordance with the principles of the Declaration of Helsinki.

ORCID

Mee Joo https://orcid.org/0000-0002-5886-0287 Nam-Hoon Kim https://orcid.org/0000-0002-1063-191X

Author Contributions

Conceptualization: MJ, NHK. Investigation: MJ. Visualization: MJ, NHK. Writing—original draft: MJ. Writing—review & editing: MJ, NHK.

Conflicts of Interest

The authors declare that they have no potential conflicts of interest.

Funding Statement

No funding to declare.

References

- Jones D, Bhatia VK, Krausz T, Pinkus GS. Crystal-storing histiocytosis: a disorder occurring in plasmacytic tumors expressing immunoglobulin kappa light chain. Hum Pathol 1999; 30: 1441-8.
- Dogan S, Barnes L, Cruz-Vetrano WP. Crystal-storing histiocytosis: report of a case, review of the literature (80 cases) and a proposed classification. Head Neck Pathol 2012; 6: 111-20.
- 3. Fang H, Chiu A, Reichard KK. Crystal-storing histiocytosis in bone marrow: a clinicopathologic study of eight cases and review of the literature. Am J Clin Pathol 2018; 149: 148-63.
- Kanagal-Shamanna R, Xu-Monette ZY, Miranda RN, et al. Crystalstoring histiocytosis: a clinicopathological study of 13 cases. Histopathology 2016; 68: 482-91.
- 5. Galeano-Valle F, Díaz-Crespo FJ, Melero-Martín R, Apaza-Chávez JE, Del-Toro-Cervera J, Demelo-Rodríguez P. Massive generalized crystal-storing histiocytosis associated with extracellular crystalline nephropathy: clinical, immunohistochemical, and ultrastructural studies of a unique disorder and review of the literature. CEN Case Rep 2019; 8: 166-72.
- Arnold CA, Frankel WL, Guo L, et al. Crystal-storing histiocytosis in the stomach: a clue to subtle hematolymphoid malignancies. Am J Surg Pathol 2018; 42: 1317-24.
- Stewart CJ, Spagnolo DV. Crystalline plasma cell inclusions in helicobacter-associated gastritis. J Clin Pathol 2006; 59: 851-4.
- 8. Joo M, Kwak JE, Chang SH, et al. Localized gastric crystal-storing histiocytosis. Histopathology 2007; 51: 116-9.
- Yano Y, Nagahama T, Matsui T, et al. Gastric crystal-storing histiocytosis detected with asymptomatic Sjogren's syndrome: report of a case and summary. Clin J Gastroenterol 2013; 6: 237-42.
- Vaid A, Caradine KD, Lai KK, Rego R. Isolated gastric crystal-storing histiocytosis: a rare marker of occult lymphoproliferative disorders. J Clin Pathol 2014; 67: 740-1.
- Joo M. Rare Gastric lesions associated with Helicobacter pylori infection: a histopathological review. J Pathol Transl Med 2017; 51: 341-51.
- Hasegawa H. Aggregates, crystals, gels, and amyloids: intracellular and extracellular phenotypes at the crossroads of immunoglobulin physicochemical property and cell physiology. Int J Cell Biol 2013; 2013: 604867.
- Joo M. Gastric mucosa-associated lymphoid tissue lymphoma masquerading as Russell body gastritis. Pathol Int 2015; 65: 396-8.
- Altindag SD, Cakir E, Ekinci N, Avci A, Dilek FH. Analysis of clinical and histopathological findings in Russell body gastritis and duodenitis. Ann Diagn Pathol 2019; 40: 66-71.