

REVIEW

Rare Gastric Lesions Associated with *Helicobacter pylori* Infection: A Histopathological Review

Mee Joo

Department of Pathology, Inje University Ilsan Paik Hospital, Goyang, Korea

Received: November 10, 2016 Accepted: April 3, 2017

Corresponding Author

Mee Joo, MD, PhD Department of Pathology, Inje University Ilsan Paik Hospital, 170 Juhwa-ro, Ilsanseo-gu, Goyang 10380, Korea Tel: +82-31-910-7141 Fax: +82-31-910-7139 E-mail: mjoo@paik.ac.kr *Helicobacter pylori* infection is associated with chronic gastritis, peptic ulcer disease, gastric adenocarcinoma, and mucosa-associated lymphoid tissue lymphoma. However, some rare gastric lesions exhibiting distinctive histological features may also be associated with *H. pylori* infection, including lymphocytic gastritis, granulomatous gastritis, Russell body gastritis, or crystal-storing histiocytosis. Although diverse factors can contribute to their development, there is convincing evidence that *H. pylori* infection may play a pathogenic role. These findings are mainly based on studies in patients with these lesions who exhibited clinical and histological improvements after *H. pylori* eradication therapy. Thus, *H. pylori* eradication therapy might be indicated in patients with no other underlying disease, particularly in countries with a high prevalence of *H. pylori* infection. This review describes the characteristic histological features of these rare lesions and evaluates the evidence regarding a causative role for *H. pylori* infection in their pathogenesis.

Key Words: Helicobacter pylori; Stomach; Gastritis; Rare; Immunoglobulins

Helicobacter pylori is a common gastric pathogen that causes gastritis, peptic ulcer disease, gastric adenocarcinoma, and mucosa-associated lymphoid tissue (MALT) lymphoma. H. pylori infection has been linked to a number of rare gastric mucosal lesions with distinctive histological features, including rare forms of gastritis, such as lymphocytic gastritis (LG)¹⁻⁵ or granulomatous gastritis (GG),^{3,4,6,7} and abnormal immunoglobulin deposits, such as Russell body gastritis (RBG)8.9 or crystal-storing histiocytosis (CSH).^{10,11} These lesions are easily diagnosed based on their distinctive histological features; however, their development can be attributed to various factors besides H. pylori infection. Therefore, the role of H. pylori as a causative organism remains debatable, and it has been suggested that H. pylori may be an "innocent bystander."^{2,4,12} Nevertheless, H. pylori eradication therapy has been linked to clinical and histological improvements in a subset of these lesions,^{7,13-21} which supports the role of H. pylori infection in their development and implies that H. pylori eradication therapy could be an effective treatment. Therefore, in this review, we investigate the relationship between these rare gastric lesions and H. pylori infection, describe their characteristic histological features, and evaluate the role of H. pylori infection in their pathogenesis.

RARE FORMS OF GASTRITIS

LG and GG are not distinct clinicopathological entities, but rather morphologic patterns of injury that can be secondary to a variety of underlying etiologies.^{2-4,6} The histological identification of intraepithelial lymphocytosis and granuloma formation are key diagnostic features of LG and GG, respectively.¹⁻⁷ However, a morphological diagnosis of LG and GG should elicit clinical and laboratory workups to identify the underlying etiology. In Western countries, LG and GG are generally classified as special forms of *H. pylori*-negative gastritis.^{3,4} However, there is convincing evidence that *H. pylori* infection contributes to the pathogenesis of both LG^{1,5} and GG,^{6,7,22} and that *H. pylori* eradication therapy may be an effective treatment.^{7,13-15,17,23,24} Thus, it is possible that subsets of LG and GG could be categorized as H. pylori-associated gastritis. The potential role of H. pylori infection in the pathogenesis of each of these lesions is described below, along with their histopathological characteristics.

Lymphocytic gastritis

LG, first described by Haot *et al.*²⁵ in 1988, is a rare form of chronic gastritis that is characterized by a dense lymphocytic infiltration of the surface and pit gastric epithelium known as "intraepithelial lymphocytosis." LG was initially considered to be

341

related to varioliform gastritis, which manifests as thickened mucosa with "octopus-sucker" targetoid erosions;^{25,26} however, the endoscopic features of LG vary according to its severity, ranging from normal to hypertrophic.^{2,27} Histologically, LG is defined by the presence of ≥ 25 intraepithelial lymphocytes (IELs) per 100 epithelial cells (Fig. 1). Gastric intraepithelial lymphocytosis is associated with a variety of conditions, including celiac disease, H. pylori infection, Crohn disease, syphilis, hypertrophic gastropathy, Ménétrier's disease, human immunodeficiency virus, and lymphoma.²⁵ However, celiac disease and *H. pylori* infection are the main causes of LG, accounting for 38% and 29% of cases, respectively.^{5,13,28} The association between LG and celiac disease is relatively well established. Mild intraepithelial lymphocytosis with a low cut-off value (≥ 8 IELs/100 epithelial cells) has been observed in 84% of patients with celiac disease,²⁹ and LG occurs in up to 45% of patients, with resolution of LG in response to a gluten-free diet.5,13,28-30

However, questions remain regarding the role of *H. pylori* infection in the development of LG due to the discrepancy between the prevalence of *H. pylori* in the general population and the inci-

dence of LG among patients with H. pylori-associated gastritis.²⁻⁴ Given the high global prevalence of *H. pylori* infection, it is unclear why the proportion of *H. pylori*-infected patients presenting with LG morphology (< 5%) is so low.⁵ Nevertheless, H. pylori eradication therapy can resolve H. pylori-associated LG by reducing IEL levels, and has been shown to improve symptoms and/or lead to regression of the gastritis, 13-16 which supports a causal role of H. pylori infection in the development of LG. Previous studies have reported that H. pylori-associated LG frequently exhibits significant neutrophilic activity in addition to intraepithelial lymphocytosis,^{2,3,16,27} which is distinct from celiac diseaseassociated LG that exhibits intraepithelial lymphocytosis without neutrophilic infiltration. In this context, Nielsen et al.27 argued that H. pylori-associated intraepithelial lymphocytosis accompanied with significant neutrophilic infiltration should be considered "chronic active gastritis," rather than LG. However, considering the fact that LG is a morphological diagnosis that is based on the presence of intraepithelial lymphocytosis (≥25 IELs per 100 epithelial cells), the use of the term "LG" remains relevant.

Interestingly, a considerable number of patients with LG and

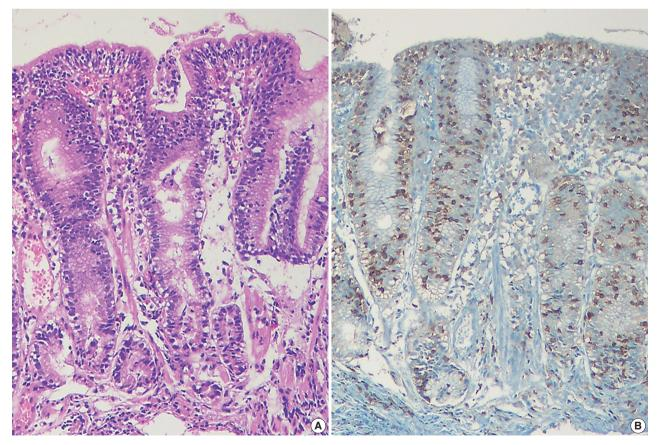

Fig. 1. Lymphocytic gastritis. (A) The biopsy specimen shows a marked increase in intraepithelial lymphocytes (IELs) (over 25 IELs per 100 epithelial cells) with a top-heavy distribution. (B) Most IELs are positive for CD3 immunostaining.

positive H. pylori serology did not exhibit histological evidence of *H. pylori* infection.^{1,14,15,27} In addition, the beneficial effects of H. pylori eradication therapy in LG have been observed in patients who had positive serology but negative histology for H. pylori.14,15 Furthermore, even when H. pylori infection has been histologically confirmed in patients with LG, colonization tends to be mild and focal.^{14,15} These results imply that failure to histologically detect *H. tylori* may be related to sampling error due to low-level infection.²⁷ Also, it is possible that LG development is a local, transient, or delayed immunological reaction to H. pylo*ri* infection, and is not a direct effect of the infection.^{1,13,14,27} Thus, if other causes can be excluded, *H. pylori* eradication therapy could be considered in symptomatic patients with LG who are histologically and/or serologically positive for H. pylori. This approach may be more appropriate in countries with a low prevalence of celiac disease and a high prevalence of H. pylori infection, even without histological detection of H. pylori.

IELs are functionally and phenotypically distinct from peripheral lymphocytes, and the majority of IELs in the gastrointestinal epithelium are CD3⁺/CD8⁺ T cells with cytotoxic potential.³¹ These IELs are thought to play an important role in mucosal immunity and have also been implicated in epithelial cell turnover by eliciting apoptosis through cytotoxic T-lymphocytes (CTLs).31,32 Recently, Han et al.33 studied IEL subpopulations and their cytotoxicity in H. pylori-infected gastric mucosa using T-cell-restricted intracellular antigen-1 (TIA-1; a marker for resting and activated CTLs) and granzyme B (GrB; a marker for activated CTLs). They found that the IELs consisted of a mixture of TIA-1⁺/GrB⁻ CTLs, TIA-1⁺/GrB⁺ CTLs, and CD4⁺ T cells in the infected mucosa. In addition, they found that H. pylori-associated LG was distinct from H. pylori gastritis, based on the increased IEL levels and changes in the cytotoxicity and distribution of the subpopulations: H. pylori-associated LG had a higher proportion of activated GrB⁺ CTLs, compared to H. pylori gastritis. There was also a parallel increase in epithelial apoptosis. Meanwhile, in a study by Oberhuber *et al.*,³⁴ the proportion of GrB⁺ CTLs in H. pylori-associated LG (10.8%) was lower than that in idiopathic LG (12%) or celiac disease-associated LG (18.9%). Thus, although LG exhibits consistent histological features (regardless of etiology), IEL characteristics may vary depending on the underlying condition, which can lead to different clinical manifestations.

Granulomatous gastritis

GG is a rare disease that is characterized by the presence of granulomas, and is detected in 0.01%-0.35% of gastric biop-

sies.^{6,7,17,35} GG can be caused by a number of factors, including systemic disease (e.g., Crohn disease, sarcoidosis, or vasculitis), infection (e.g., tuberculosis, histoplasmosis, or syphilis), underlying malignancy, or foreign bodies.^{4,6,7,36} Crohn's disease and gastric sarcoidosis are the two leading causes of GG, accounting for 20%–50% of cases in Western countries.^{6,35} Isolated or idiopathic granulomatous gastritis (IGG) was first described by Fahimi *et al.*³⁷ in 1965, and is diagnosed by the exclusion of other granulomatous diseases. However, whether IGG can be considered a discrete condition remains controversial, as it is possible that a clear etiology could be identified through a more meticulous clinical work-up and long-term follow-up.

Dhillon and Sawyerr²² first reported an association between GG and H. pylori infection in 1989. Since then a number of reports have been published that support their findings.^{67,17,18,23,24,38-42} These reports demonstrated that the mucosa surrounding granulomas in GG exhibits typical histological features of H. pylori gastritis, that features suggestive of other etiologies are absent, and that H. pylori eradication therapy can result in GG resolution. However, whether H. pylori plays a causative role in the pathogenesis of GG remains debatable. First, the incidence of GG is abnormally low relative to the *H. pylori* prevalence in the general population.^{6,7,12,35} Although Ectors et al.⁶ and Maeng et al.7 have reported the presence of H. pylori in 92% and 89% of GG cases, respectively, the overall incidences of GG were only 0.27% and 0.08%, respectively. Second, H. pylori organisms are rarely found within granulomas, implying H. pylori infection is a comorbidity rather than a cause in GG pathogenesis. Lastly, in cases of GG with H. pylori infection, granulomas often persist for 3-17 months after *H. pylori* eradication therapy,^{17,24,39} making its efficacy in GG questionable. It is plausible that although H. pylori can cause GG, granuloma formation is the result of a rare host response as opposed to a direct effect. Thus, H. pylori eradication therapy would be less effective in the resolution of GG, compared to its efficacy in conventional H. pylori gastritis.

Histologically, *H. pylori*–associated GG exhibits small nonnecrotizing epithelioid granulomas with Langhans giant cells (Fig. 2), which are similar to those that are associated with sarcoidosis or Crohn disease. These granulomas tend to form in distinctive locations, such as the foveolar isthmi,⁶ with Maeng *et al.*⁷ reporting that the majority (66.7%) of granulomas were found there. They are also often in contact with a damaged pit (where *H. pylori* are commonly found) and are frequently accompanied by prominent neutrophilic infiltration, which distinguishes them from the granulomas that are observed in Crohn disease or sarcoidosis.^{6,7} However, this characteristic morphology and local-

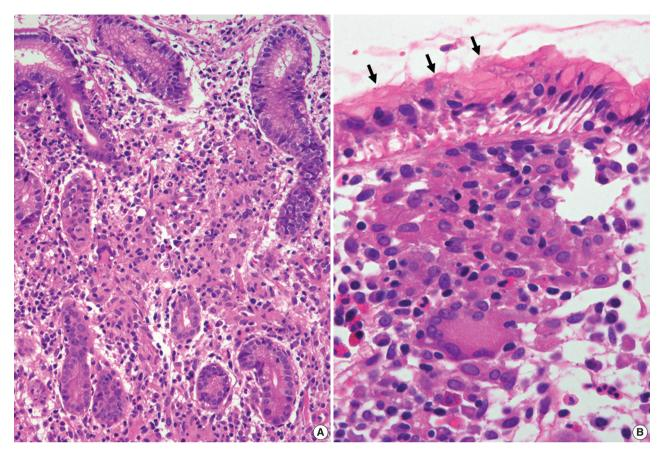

Fig. 2. Granulomatous gastritis. (A) The biopsy specimen demonstrates diffuse chronic active gastritis with confluent granulomas including multinucleated giant cells. (B) A well-defined granuloma is noted just below the surface foveolar epithelium. Some *Helicobacter pylori* organisms are seen (arrows).

ization has not been consistently reported in subsequent studies.^{18,23,24,40-42} Therefore, there are no distinct histologic features that could be used to confirm *H. pylori*–associated GG. Rather, it appears that the conditions in the mucosa surrounding granulomas are more informative,^{3,4,7} as the presence of *H. pylori* and neutrophil-rich chronic active gastritis (associated with glandular atrophy or intestinal metaplasia) increase the likelihood of *H. pylori* infection. Taken together, although the presence of *H. pylori* in the vicinity of granulomas does not imply a causative association, *H. pylori* eradication therapy should be considered when there are no other underlying disease except *H. pylori* infection.

INTRACELLULAR IMMUNOGLOBULIN ACCUMULATION IN ASSOCIATION WITH HELICOBACTER PYLORI INFECTION

Immunoglobulin accumulations can be found in reactive and neoplastic plasma cells and include large intracytoplasmic spherical inclusions (Russell bodies), small intracytoplasmic morular inclusions (Mott cells), intranuclear inclusions (Dutcher bodies), and rare angular- or needle-shaped intracytoplasmic crystalline inclusions. These accumulations are associated with chronic inflammation with plasmacytosis, autoimmune disease, multiple myeloma, or other B-cell lymphomas.43-45 Although the exact mechanism of immunoglobulin accumulation is unclear, it may be due to simple over-production, altered production, abnormal secretion, or impaired excretion.^{46,47} In the gastric mucosa, diffuse plasma cell infiltration with immunoglobulin overproduction may result from chronic over-stimulation of plasma cells by mucosal pathogens, especially H. pylori. Scattered Russell bodies are often observed with H. pylori gastritis, whereas Dutcher bodies are frequently associated with low-grade MALT lymphoma. However, RBG and CSH are rarely reported in the stomach.^{9,10} As the incidence of these lesions is low relative to H. pylori-associated gastritis, the contribution of H. pylori infection to their development is questionable. Furthermore, careful evaluation of their underlying cause is essential, as they can be associated with

monoclonal gammopathy or lymphoreticular neoplasms.^{20,43,48} The possible connections between *H. pylori* infection and these immunoglobulin accumulations, diagnostically relevant histological features, and biological significance are described below.

Russell body gastritis

The first case of RBG was reported by Tazawa and Tsutsumi in 1998.¹⁹ RBG is a rare form of chronic gastritis characterized by localized accumulation of Mott cells, which are plasma cells with a cytoplasm packed with small spherical inclusions (Fig. 3A, B). These lesions are rare, and only 30 cases of RBG have been published to date in the English literature.^{8,9,19-21,48-61} The clinical and pathological features of RBG are summarized in Table 1. Although its pathogenesis has not been fully elucidated, there is evidence to support a strong association between *H. pylori* infection

and RBG development. For example, *H. pylori* is detected in approximately two-thirds of patients with RBG.^{89,19-21,48,50,52,53,55,57,60,61} Few other infections that have been reported with RBG include human immunodeficiency virus (three patients),^{51,53,59} hepatitis C virus (one patient),⁵⁸ and candida esophagitis (one case).⁴⁹ In addition, more than 60% of patients with RBG exhibit lesion regression following *H. pylori* eradication therapy.^{19-21,53,60} Furthermore, it has been reported that highly virulent *H. pylori* genotypes (vacA and cagA) are associated with the formation of Russell bodies and Mott cells in the antral mucosa.⁶²

Immunoglobulin light chain restriction is generally considered to be proof of monoclonality and is an important indicator of Bcell neoplasia. Interestingly, light chain restriction was detected via immunohistochemistry in 12 out of 30 cases of RBG (kappa restriction in 11 cases and lambda restriction in one case).^{9,20,48,58,61}

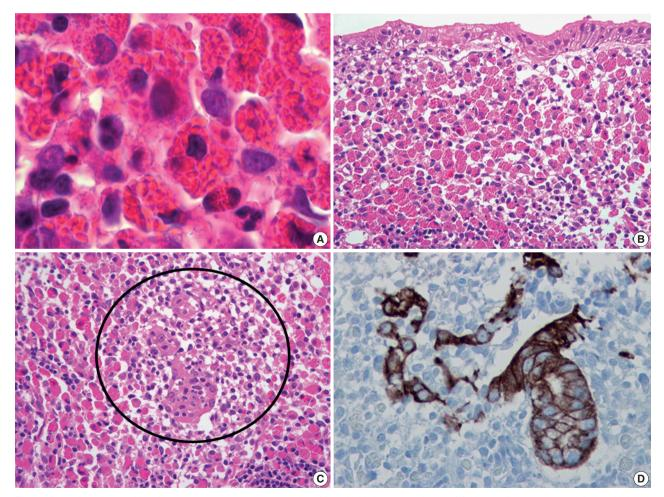

Fig. 3. Russell body gastritis with concomitant mucosa-associated lymphoid tissue lymphoma. (A) Mott cells are plasma cells in which the cytoplasm is packed with multiple variable-sized Russell bodies. (B) The lamina propria of the gastric mucosa is expanded by extensive infiltration of Mott cells, consistent with Russell body gastritis. (C) Small- to intermediate-sized atypical lymphoid cells, morphologically consistent with centrocyte-like cells are admixed with Mott cells and destroy adjacent gastric glands to form a lymphoepithelial lesion (circle). (D) Immunostaining for cytokeratin highlights a lymphoepithelial lesion.

Case	Study	Age (yr)/ Sex	Endoscopic finding	Helicobacte pylori infection	er Ig light chain of Mott cells	Gastric lesion coexisted	HPET/ Resolution of RBG	Others
1	Tazawa and Tsutsumi ¹⁹	53/M	Multiple ulcer scars	Yes	Polyclonal	None	Done/Yes	-
2	Erbersdobler et al.49	80/F	Irregular mucosal swelling	No	Polyclonal	None	NS	<i>Candida</i> esophagitis
3	Ensari et al.50	70/M	Flattened gastric folds	Yes	Polyclonal	None	Done/NS	-
4	Paik et al.8	47/F	Erythematous swelling	Yes	Polyclonal	None	Done/NS	-
5	Paik et al.8	53/F	Yellowish raised lesion	Yes	Polyclonal	None	Done/NS	-
6	Wolkersdörfer et al.20	54/M	Erythema and erosions	Yes	Monoclonal (λ)	None	Done/Yes	MGUS
7	Drut and Olenchuk ⁵¹	34/M	Elevation with central macule	No	Polyclonal	None	NS	HIV infection
8	Pizzolitto et al.52	60/F	Minute-raised granular areas	Yes	Polyclonal	None	Done/NS	-
9	Licci et al.53	59/M	Hyperemia	Yes	Polyclonal	None	Done/Yes	HIV infection
10	Habib et al. ⁵⁴	75/M	Nodular chronic active gastritis	No	Polyclonal	None	NS	-
11	Shinozaki <i>et al.</i> 55	74/M	Centrally ulcerated bulky mass	Yes	Polyclonal	EBV-positive carcinoma	No	-
12	Shinozaki et al.55	29/F	Ulcerated mass	Yes	Polyclonal	EBV-positive carcinoma	No	-
13	Del Gobbo et al.56	78/F	Hyperemic gastric mucosa	No	Polyclonal	None	No	-
14	Wolf et al.57	67/M	Exophytic tumor	Yes	NS	Signet ring cell carcinoma	No	-
15	Coryne and Azadeh58	49/M	Severe raised erosive gastritis	No	Monoclonal (ĸ)	None	NS	HCV infectior
16	Bhalla et al.59	82/M	Gastritis	No	Polyclonal	None	NS	HIV infection
17	Karabagli and Gokturk ⁶⁰	60/M	Large ulcerofungating mass	Yes	Polyclonal	None	Done/Yes	-
18	Yoon <i>et al.</i> ²¹	57/M	Elevation with central depression	Yes	Polyclonal	None	Done/Yes	-
19	Yoon et al. ²¹	43/M	Whitish flat lesion with nodularity	Yes	Polyclonal	None	Done/Yes	-
20	Araki et al.61	74/F	Ulcer	Yes	Monoclonal (ĸ)	None	No	-
21	Zhang et al.9	78/F	Gastritis with uneven mucosa	No	Monoclonal (ĸ)	None	No	-
22	Zhang et al.9	77/F	Gastritis with uneven mucosa	Yes	Monoclonal (ĸ)	None	No	-
23	Zhang et al.9	77/F	Punctiform erosion	Yes	Monoclonal (ĸ)	None	No	-
24	Zhang et al.9	56/M	Raised erosion	Yes	Monoclonal (ĸ)	None	No	-
25	Zhang et al.9	76/M	Erythema	Yes	Monoclonal (ĸ)	None	No	-
26	Zhang et al.9	50/M	Flat and raised erosions	Yes	Monoclonal (ĸ)	None	No	-
27	Zhang et al.9	28/M	Erythema	No	Monoclonal (ĸ)	None	No	-
28	Zhang et al.9	24/F	Erythema	No	Monoclonal (ĸ)	None	No	-
29	Zhang et al.9	66/M	Ulceration	No	NA	None	No	-
30	J00 ⁴⁸	56/M	Hyperemia and micronodularity	Yes	Monoclonal (κ)	MALT lymphoma	No	-

Table 1. Clinical and	pathologic findings	of previously publishe	d cases of Russell body	gastritis in the English literature

HPET, Helicobacter pylori eradication therapy; RBG, Russell body gastritis; M, male; F, female; NS, not stated; MGUS, monoclonal gammopathy of undetermined significance; HIV, human immunodeficiency virus; EBV, Epstein-Barr virus; HCV, hepatitis C virus; NA, not assessed; MALT, mucosa-associated lymphoid tissue.

Ten of these cases were localized gastric lesions with no associated lymphoid malignancy or plasma cell disorder, although one case was associated with low-grade MALT lymphoma,⁴⁸ and another with concomitant monoclonal gammopathy of undetermined significance.²⁰ This could be explained by the findings of Girón and Shah,⁶³ who reported that approximately 50% of patients with *H. pylori* infection exhibit either kappa or lambda light chain elevation, and suggested that *H. pylori* infection might contribute to immunoglobulin light chain dysfunction. Thus, RBG may be closely associated with *H. pylori* infection, and the majority of RBG cases may be reactive in nature, even when light

chain monoclonality is detected. Nevertheless, pathologists should be aware of the possibility of concomitant lymphoid neoplasms.

Given the strong association with *H. pylori* infection, it is possible that RBG, gastric carcinoma, or MALT lymphoma might occur simultaneously in the same patient. Previous reports describe Mott cell proliferation (features of RBG) in association with gastric carcinoma, including two cases of Epstein-Barr virus–positive lymphoepithelioma-like carcinoma,⁵⁵ and one case of signet ring cell carcinoma.⁵⁷ In these cases, Mott cell proliferation was likely a reactive paraneoplastic event, given that the carcinoma and Mott cells did not mix and that the Mott cells were polyclonal. However, in the previously described case of RBG with concomitant MALT lymphoma,⁴⁸ the Mott cells were mixed with the neoplastic centrocyte-like cells (Fig. 3C) and exhibited IgM kappa monoclonality, which indicates the proliferating Mott cells were neoplastic components of MALT lymphoma.

Morphologically, Mott cells with eccentric nuclei and abundant eosinophilic cytoplasm are similar to poorly differentiated carcinoma cells or signet ring cells. In addition, in cases with abundant Mott cells and a few neoplastic cells, neoplastic cells may not be easily detected. Thus, immunostaining for cytokeratin should be conducted to exclude associated carcinoma.^{55,57} Furthermore, if light chain monoclonality is detected, pathologists should consider associated MALT lymphoma and perform ancillary immunostaining (e.g., for CD20 and cytokeratin) to identify centrocytelike cells and lymphoepithelial lesions (Fig. 3D).⁴⁸

Crystal-storing histiocytosis

CSH is a rare condition, which often occurs with disorders such as monoclonal gammopathy, B-cell lymphoma, or plasma cell myeloma.43,64,65 Although many cases of CSH are systemic, organ-confined CSH has been described in the lung, lymph node, kidney, thyroid, thymus, parotid gland, and cornea.43,65-71 CSH is extremely rare in the stomach, and only eight cases of gastric CSH have been described to date in the English literature (Table 2).^{10,11,43,71,72} Among these, H. pylori infection was identified in four patients (50%) who did not exhibit concomitant gastric lesions (except for H. pylori gastritis) or a systemic disorder that might have caused monoclonal gammopathy.^{10,11} In the other four patients, there was no mention of *H. pylori* infection, 43,71,72 and two of them were subsequently diagnosed with thymic lymphoma⁴³ and plasma cell myeloma,⁷¹ respectively. Therefore, although overproduction of immunoglobulin due to H. pylori infection could be a plausible cause of isolated gastric CSH, clinical workup is needed to exclude the possibility that it is a manifestation of underlying lymphoma or plasma cell myeloma. Light chain restriction was detected in five of seven cases (kappa restriction in two case and lambda restriction in three cases),^{10,71,72} all of which except one had no associated B-cell/plasmacytic neoplasms. Thus, light chain restriction detected in isolated gastric CSH does not necessarily mean that it is associated with B-cell or plasmacytic neoplasm. Meanwhile, because no studies have reported CSH responding to *H. pylori* eradication therapy, its effectiveness is unclear.

Histologically, CSH is characterized by diffuse infiltrations of large, oval, polygonal, and, occasionally, spindle cells, with abundant eosinophilic cytoplasm and small eccentric nuclei. The eosinophilic cytoplasm is filled with elongated, rectangular, and needle-shaped/fibrillary crystalline inclusions (Fig. 4). These crystalline inclusions are approximately 5–20 nm long and are frequently arranged in parallel arrays.^{11,43,66} At low magnification, nodular aggregates of these cells can sometimes resemble adult rhabdomyomas or granular cell tumors in the way that they expand or displace normal structures, and proliferations of benign-looking histiocyte-like cells can also resemble Gaucher disease or malakoplakia.^{43,65,73,74} Therefore, immunostaining for desmin, smooth muscle actin, S100 protein, and immunoglobulin light chains can facilitate an accurate diagnosis.^{11,43,65,66,74}

CONCLUSION

This review examined several rare gastric lesions that have distinctive histological characteristics and are associated with a variety of conditions, including *H. pylori* infection. Although *H. pylori* may be a cause in many of these conditions, the association cannot be viewed as definite, given the low incidence of these lesions relative to the high prevalence of *H. pylori* infection, regional differences in the prevalence of *H. pylori* infection, and the possibility of other causative disorders. However, it is reasonable to consider *H. pylori* once other potential etiologies have been excluded. In addition, it is not advisable to consider *H. pylori* to be an "innocent bystander," given the considerable proportion of these lesions that can be regressed or cured with *H. pylori* eradication therapy. Therefore, it is important that pathologists properly identify a lesion's cause in order to ensure ap-

Table 2. Clinical and pathologic findings of six cases of gastric crystal-storing histiocytosis

Case No.	Study	Age (yr)/Sex	Endoscopic finding	lg light chains	Crystal-ctoring cells	Helicobacter pylori infection
1	Jones et al.43	35/F	NS	Polyclonal	Histiocytes	NS
2	Stewart and Spagnolo ¹⁰	82/M	Gastritis	Monoclonal (IgAλ)	Plasma cells	Positive
3	Stewart and Spagnolo ¹⁰	81/M	Gastritis	NA	Plasma cells	Positive
4	Stewart and Spagnolo ¹⁰	52/F	Gastritis	Monoclonal (IgAλ)	Plasma cells	Positive
5	Joo et al.11	56/F	Polyps (three)	Polyclonal	Plasma cells and histiocytes	Positive
6	Vaid et al.72	NS	Submucosal tumor	Monoclonal (ĸ)	Histiocytes	NS

F, female; NS, not stated; M, male; NA, not assessed.

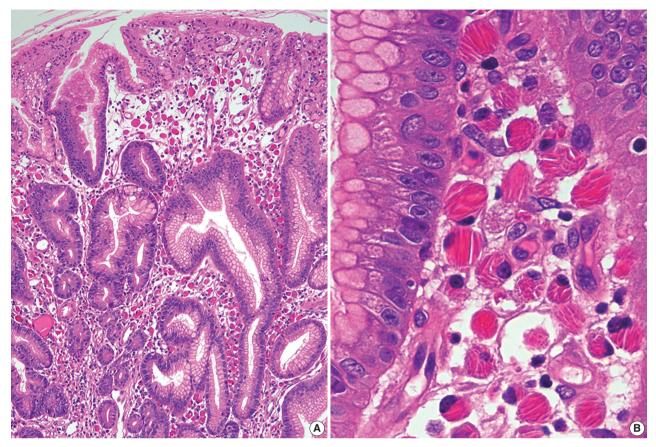

Fig. 4. Gastric crystal-storing histiocytosis. (A) The biopsy specimen demonstrates many large pinkish mononuclear cells in the lamina propria. (B) Higher magnification of mononuclear cells shows densely eosinophilic, refractile, needle-shaped, intracytoplasmic crystalline inclusions.

propriate patient management. In this context, *H. pylori* should be considered as a possible cause in areas where it is prevalent. Further investigation is needed to confirm the role of *H. pylori* in the development of rare gastric lesions.

Conflicts of Interest

No potential conflict of interest relevant to this article was reported.

REFERENCES

- Dixon MF, Wyatt JI, Burke DA, Rathbone BJ. Lymphocytic gastritisrelationship to Campylobacter pylori infection. J Pathol 1988; 154: 125-32.
- Carmack SW, Lash RH, Gulizia JM, Genta RM. Lymphocytic disorders of the gastrointestinal tract: a review for the practicing pathologist. Adv Anat Pathol 2009; 16: 290-306.
- 3. Genta RM, Lash RH. Helicobacter pylori-negative gastritis: seek, yet

ye shall not always find. Am J Surg Pathol 2010; 34: e25-34.

- Srivastava A, Lauwers GY. Pathology of non-infective gastritis. Histopathology 2007; 50: 15-29.
- Wu TT, Hamilton SR. Lymphocytic gastritis: association with etiology and topology. Am J Surg Pathol 1999; 23: 153-8.
- Ectors NL, Dixon MF, Geboes KJ, Rutgeerts PJ, Desmet VJ, Vantrappen GR. Granulomatous gastritis: a morphological and diagnostic approach. Histopathology 1993; 23: 55-61.
- Maeng L, Lee A, Choi K, Kang CS, Kim KM. Granulomatous gastritis: a clinicopathologic analysis of 18 biopsy cases. Am J Surg Pathol 2004; 28: 941-5.
- Paik S, Kim SH, Kim JH, Yang WI, Lee YC. Russell body gastritis associated with *Helicobacter pylori* infection: a case report. J Clin Pathol 2006; 59: 1316-9.
- Zhang H, Jin Z, Cui R. Russell body gastritis/duodenitis: a case series and description of immunoglobulin light chain restriction. Clin Res Hepatol Gastroenterol 2014; 38: e89-97.
- Stewart CJ, Spagnolo DV. Crystalline plasma cell inclusions in helicobacter-associated gastritis. J Clin Pathol 2006; 59: 851-4.

- Joo M, Kwak JE, Chang SH, et al. Localized gastric crystal-storing histiocytosis. Histopathology 2007; 51: 116-9.
- Renault M, Goodier A, Subramony C, Hood B, Bishop P, Nowicki M. Age-related differences in granulomatous gastritis: a retrospective, clinicopathological analysis. J Clin Pathol 2010; 63: 347-50.
- Hayat M, Arora DS, Dixon MF, Clark B, O'Mahony S. Effects of *Helicobacter pylori* eradication on the natural history of lymphocytic gastritis. Gut 1999; 45: 495-8.
- Madisch A, Miehlke S, Neuber F, *et al.* Healing of lymphocytic gastritis after *Helicobacter pylori* eradication therapy--a randomized, double-blind, placebo-controlled multicentre trial. Aliment Pharmacol Ther 2006; 23: 473-9.
- 15. Müller H, Volkholz H, Stolte M. Healing of lymphocytic gastritis by eradication of *Helicobacter pylori*. Digestion 2001; 63: 14-9.
- Niemelä S, Karttunen T, Kerola T, Karttunen R. Ten year follow up study of lymphocytic gastritis: further evidence on *Helicobacter pylori* as a cause of lymphocytic gastritis and corpus gastritis. J Clin Pathol 1995; 48: 1111-6.
- Miyamoto M, Haruma K, Yoshihara M, et al. Isolated granulomatous gastritis successfully treated by *Helicobacter pylori* eradication: a possible association between granulomatous gastritis and *Helicobacter pylori*. J Gastroenterol 2003; 38: 371-5.
- Ozturk Y, Buyukgebiz B, Ozer E, Arslan N, Bekem O, Hizli S. Resolution of *Helicobacter pylori* associated granulomatous gastritis in a child after eradication therapy. J Pediatr Gastroenterol Nutr 2004; 39: 286-7.
- Tazawa K, Tsutsumi Y. Localized accumulation of Russell bodycontaining plasma cells in gastric mucosa with *Helicobacter pylori* infection: 'Russell body gastritis'. Pathol Int 1998; 48: 242-4.
- Wolkersdörfer GW, Haase M, Morgner A, Baretton G, Miehlke S. Monoclonal gammopathy of undetermined significance and Russell body formation in *Helicobacter pylori* gastritis. Helicobacter 2006; 11: 506-10.
- Yoon JB, Lee TY, Lee JS, *et al.* Two cases of Russell body gastritis treated by *Helicobacter pylori* eradication. Clin Endosc 2012; 45: 412-6.
- Dhillon AP, Sawyerr A. Granulomatous gastritis associated with Campylobacter pylori. APMIS 1989; 97: 723-7.
- Delgado JS, Landa E, Ben-Dor D. Granulomatous gastritis and *Heli-cobacter pylori* infection. Isr Med Assoc J 2013; 15: 317-8.
- Koyama S, Nagashima F. Idiopathic granulomatous gastritis with multiple aphthoid ulcers. Intern Med 2003; 42: 691-5.
- Haot J, Hamichi L, Wallez L, Mainguet P. Lymphocytic gastritis: a newly described entity: a retrospective endoscopic and histological study. Gut 1988; 29: 1258-64.
- 26. Haot J, Jouret A, Willette M, Gossuin A, Mainguet P. Lymphocytic

gastritis: prospective study of its relationship with varioliform gastritis. Gut 1990; 31: 282-5.

- Nielsen JA, Roberts CA, Lager DJ, Putcha RV, Jain R, Lewin M. Lymphocytic gastritis is not associated with active *Helicobacter pylori* infection. Helicobacter 2014; 19: 349-55.
- Feeley KM, Heneghan MA, Stevens FM, McCarthy CF. Lymphocytic gastritis and coeliac disease: evidence of a positive association. J Clin Pathol 1998; 51: 207-10.
- Alsaigh N, Odze R, Goldman H, Antonioli D, Ott MJ, Leichtner A. Gastric and esophageal intraepithelial lymphocytes in pediatric celiac disease. Am J Surg Pathol 1996; 20: 865-70.
- Bhatti TR, Jatla M, Verma R, Bierly P, Russo PA, Ruchelli ED. Lymphocytic gastritis in pediatric celiac disease. Pediatr Dev Pathol 2011; 14: 280-3.
- Oberhuber G, Vogelsang H, Stolte M, Muthenthaler S, Kummer JA, Radaszkiewicz T. Evidence that intestinal intraepithelial lymphocytes are activated cytotoxic T cells in celiac disease but not in giardiasis. Am J Pathol 1996; 148: 1351-7.
- 32. Inagaki-Ohara K, Nishimura H, Sakai T, Lynch DH, Yoshikai Y. Potential for involvement of Fas antigen/Fas ligand interaction in apoptosis of epithelial cells by intraepithelial lymphocytes in murine small intestine. Lab Invest 1997; 77: 421-9.
- Han SH, Joo M, Kim KM. High proportion of granzyme B+ intraepithelial lymphocytes contributes to epithelial apoptosis in *Helicobacter pylori*-associated lymphocytic gastritis. Helicobacter 2013; 18: 290-8.
- 34. Oberhuber G, Bodingbauer M, Mosberger I, Stolte M, Vogelsang H. High proportion of granzyme B-positive (activated) intraepithelial and lamina propria lymphocytes in lymphocytic gastritis. Am J Surg Pathol 1998; 22: 450-8.
- 35. Shapiro JL, Goldblum JR, Petras RE. A clinicopathologic study of 42 patients with granulomatous gastritis. Is there really an "idiopathic" granulomatous gastritis? Am J Surg Pathol 1996; 20: 462-70.
- El Demellawy D, Otero C, Radhi J. Primary gastric lymphoma with florid granulomatous reaction. J Gastrointestin Liver Dis 2009; 18: 99-101.
- Fahimi HD, Deren JJ, Gottlieb LS, Zamcheck N. Isolated granulomatous gastritis: its relationship to disseminated sarcoidosis and regional enteritis. Gastroenterology 1963; 45: 161-75.
- Sandmeier D, Bouzourene H. Does idiopathic granulomatous gastritis exist? Histopathology 2005; 46: 352-3.
- Kim YS, Lee HK, Kim JO, *et al.* A case of *H. pylori*-associated granulomatous gastritis with hypertrophic gastropathy. Gut Liver 2009; 3: 137-40.
- Fuentebella J, Bass D, Longacre T, Ro K. Abdominal pain, gastrointestinal bleeding, and weight loss in a 17-year-old male. Dig Dis Sci

2009; 54: 722-4.

- Gonen C, Sarioglu S, Akpinar H. Magnifying endoscopic features of granulomatous gastritis. Dig Dis Sci 2009; 54: 1602-3.
- Yamane T, Uchiyama K, Ishii T, et al. Isolated granulomatous gastritis showing discoloration of lesions after *Helicobacter pylori* eradication. Dig Endosc 2010; 22: 140-3.
- Jones D, Bhatia VK, Krausz T, Pinkus GS. Crystal-storing histiocytosis: a disorder occurring in plasmacytic tumors expressing immunoglobulin kappa light chain. Hum Pathol 1999; 30: 1441-8.
- Gebbers JO, Otto HF. Plasma cell alterations in ulcerative colitis: an electron microscopic study. Pathol Eur 1976; 11: 271-9.
- van den Tweel JG, Taylor CR, Parker JW, Lukes RJ. Immunoglobulin inclusions in non-Hodgkin's lymphomas. Am J Clin Pathol 1978; 69: 306-13.
- 46. Hasegawa H. Aggregates, crystals, gels, and amyloids: intracellular and extracellular phenotypes at the crossroads of immunoglobulin physicochemical property and cell physiology. Int J Cell Biol 2013; 2013: 604867.
- 47. Valetti C, Grossi CE, Milstein C, Sitia R. Russell bodies: a general response of secretory cells to synthesis of a mutant immunoglobulin which can neither exit from, nor be degraded in, the endoplasmic reticulum. J Cell Biol 1991; 115: 983-94.
- Joo M. Gastric mucosa-associated lymphoid tissue lymphoma masquerading as Russell body gastritis. Pathol Int 2015; 65: 396-8.
- Erbersdobler A, Petri S, Lock G. Russell body gastritis: an unusual, tumor-like lesion of the gastric mucosa. Arch Pathol Lab Med 2004; 128: 915-7.
- Ensari A, Savas B, Okcu Heper A, Kuzu I, Idilman R. An unusual presentation of *Helicobacter pylori* infection: so-called "Russell body gastritis". Virchows Arch 2005; 446: 463-6.
- 51. Drut R, Olenchuk AB. Images in pathology: Russell body gastritis in an HIV-positive patient. Int J Surg Pathol 2006; 14: 141-2.
- Pizzolitto S, Camilot D, DeMaglio G, Falconieri G. Russell body gastritis: expanding the spectrum of *Helicobacter pylori*-related diseases? Pathol Res Pract 2007; 203: 457-60.
- Licci S, Sette P, Del Nonno F, Ciarletti S, Antinori A, Morelli L. Russell body gastritis associated with *Helicobacter pylori* infection in an HIV-positive patient: case report and review of the literature. Z Gastroenterol 2009; 47: 357-60.
- 54. Habib C, Gang DL, Ghaoui R, Pantanowitz L. Russell body gastritis. Am J Hematol 2010; 85: 951-2.
- Shinozaki A, Ushiku T, Fukayama M. Prominent Mott cell proliferation in Epstein-Barr virus-associated gastric carcinoma. Hum Pathol 2010; 41: 134-8.
- Del Gobbo A, Elli L, Braidotti P, Di Nuovo F, Bosari S, Romagnoli S. Helicobacter pylori-negative Russell body gastritis: case report. World

J Gastroenterol 2011; 17: 1234-6.

- Wolf EM, Mrak K, Tschmelitsch J, Langner C. Signet ring cell cancer in a patient with Russell body gastritis: a possible diagnostic pitfall. Histopathology 2011; 58: 1178-80.
- Coyne JD, Azadeh B. Russell body gastritis: a case report. Int J Surg Pathol 2012; 20: 69-70.
- Bhalla A, Mosteanu D, Gorelick S, Hani el F. Russell body gastritis in an HIV positive patient: case report and review of literature. Conn Med 2012; 76: 261-5.
- Karabagli P, Gokturk HS. Russell body gastritis: case report and review of the literature. J Gastrointestin Liver Dis 2012; 21: 97-100.
- Araki D, Sudo Y, Imamura Y, Tsutsumi Y. Russell body gastritis showing IgM kappa-type monoclonality. Pathol Int 2013; 63: 565-7.
- 62. Soltermann A, Koetzer S, Eigenmann F, Komminoth P. Correlation of *Helicobacter pylori* virulence genotypes vacA and cagA with histological parameters of gastritis and patient's age. Mod Pathol 2007; 20: 878-83.
- Giron JA, Shah SL. *Helicobacter pylori* infection and light chain gammopathy. Clin Dev Immunol 2013; 2013: 348562.
- 64. Lebeau A, Zeindl-Eberhart E, Müller EC, et al. Generalized crystalstoring histiocytosis associated with monoclonal gammopathy: molecular analysis of a disorder with rapid clinical course and review of the literature. Blood 2002; 100: 1817-27.
- 65. Dogan S, Barnes L, Cruz-Vetrano WP. Crystal-storing histiocytosis: report of a case, review of the literature (80 cases) and a proposed classification. Head Neck Pathol 2012; 6: 111-20.
- Ionescu DN, Pierson DM, Qing G, Li M, Colby TV, Leslie KO. Pulmonary crystal-storing histiocytoma. Arch Pathol Lab Med 2005; 129: 1159-63.
- Hirota S, Miyamoto M, Kasugai T, Kitamura Y, Morimura Y. Crystalline light-chain deposition and amyloidosis in the thyroid gland and kidneys of a patient with myeloma. Arch Pathol Lab Med 1990; 114: 429-31.
- 68. Stirling JW, Henderson DW, Rozenbilds MA, Skinner JM, Filipic M. Crystalloidal paraprotein deposits in the cornea: an ultrastructural study of two new cases with tubular crystalloids that contain IgG kappa light chains and IgG gamma heavy chains. Ultrastruct Pathol 1997; 21: 337-44.
- 69. Papla B, Spólnik P, Rzenno E, et al. Generalized crystal-storing histiocytosis as a presentation of multiple myeloma: a case with a possible pro-aggregation defect in the immunoglobulin heavy chain. Virchows Arch 2004; 445: 83-9.
- Llobet M, Castro P, Barceló C, Trull JM, Campo E, Bernadó L. Massive crystal-storing histicytosis associated with low-grade malignant B-cell lymphoma of MALT-type of the parotid gland. Diagn Cytopathol 1997; 17: 148-52.

- Kanagal-Shamanna R, Xu-Monette ZY, Miranda RN, *et al.* Crystalstoring histiocytosis: a clinicopathological study of 13 cases. Histopathology 2016; 68: 482-91.
- Vaid A, Caradine KD, Lai KK, Rego R. Isolated gastric crystal-storing histiocytosis: a rare marker of occult lymphoproliferative disorders. J Clin Pathol 2014; 67: 740-1.
- 73. Kapadia SB, Enzinger FM, Heffner DK, Hyams VJ, Frizzera G. Crys-

tal-storing histiocytosis associated with lymphoplasmacytic neoplasms: report of three cases mimicking adult rhabdomyoma. Am J Surg Pathol 1993; 17: 461-7.

74. Kusakabe T, Watanabe K, Mori T, Iida T, Suzuki T. Crystal-storing histiocytosis associated with MALT lymphoma of the ocular adnexa: a case report with review of literature. Virchows Arch 2007; 450: 103-8.